
REVIEW

On the causes of persistent apical periodontitis: a review

P. N. R. Nair

Institute of Oral Biology, Section of Oral Structures and Development, Centre of Dental and Oral Medicine, University of Zurich, Zurich, Switzerland

Abstract

Nair PNR. On the causes of persistent apical periodontitis: a review. *International Endodontic Journal*, **39**, 249–281, 2006.

Apical periodontitis is a chronic inflammatory disorder of periradicular tissues caused by aetiological agents of endodontic origin. Persistent apical periodontitis occurs when root canal treatment of apical periodontitis has not adequately eliminated intraradicular infection. Problems that lead to persistent apical periodontitis include: inadequate aseptic control, poor access cavity design, missed canals, inadequate instrumentation, debridement and leaking temporary or permanent restorations. Even when the most stringent procedures are followed, apical periodontitis may still persist as asymptomatic radiolucencies, because of the complexity of the root canal system formed by the main and accessory canals, their ramifications and anastomoses where residual infection can persist. Further, there are extraradicular factors – located within the inflamed periapical tissue – that can interfere with post-treatment healing of apical periodontitis. The causes of

apical periodontitis persisting after root canal treatment have not been well characterized. During the 1990s, a series of investigations have shown that there are six biological factors that lead to asymptomatic radiolucencies persisting after root canal treatment. These are: (i) intraradicular infection persisting in the complex apical root canal system; (ii) extraradicular infection, generally in the form of periapical actinomycosis; (iii) extruded root canal filling or other exogenous materials that cause a foreign body reaction; (iv) accumulation of endogenous cholesterol crystals that irritate periapical tissues; (v) true cystic lesions, and (vi) scar tissue healing of the lesion. This article provides a comprehensive overview of the causative factors of non-resolving periapical lesions that are seen as asymptomatic radiolucencies post-treatment.

Keywords: aetiology, endodontic failures, persistent apical radiolucency, non-healing apical periodontitis, refractory periapical lesions, persistent apical periodontitis.

Received 27 September 2005; accepted 24 November 2005

Introduction

Apical periodontitis is an inflammatory disorder of periradicular tissues caused by persistent microbial

infection within the root canal system of the affected tooth (Kakehashi *et al.* 1965, Sundqvist 1976). The infected and necrotic pulp offers a selective habitat for the organisms (Fabricius *et al.* 1982b). The microbes grow in sessile biofilms, aggregates, coaggregates, and also as planktonic cells suspended in the fluid phase of the canal (Nair 1987). A biofilm (Costerton *et al.* 2003) is a community of microorganisms embedded in an exopolysaccharide matrix that adheres onto a moist surface whereas planktonic organisms are free-floating single microbial cells in an aqueous environment.

Correspondence: Dr P. N. R. Nair, Institute of Oral Biology, Section of Oral Structures and Development (OSD), Centre of Dental & Oral Medicine, University of Zurich, Plattenstrasse 11, CH-8028 Zurich, Switzerland (Tel.: +41 44 634 31 42; fax: +41 44 312 32 81; e-mail: nair@zzmk.unizh.ch).

Microorganisms protected in biofilms are greater than one thousand times more resistant to biocides as the same organisms in planktonic form (Wilson 1996, Costerton & Stewart 2000).

There is consensus that apical periodontitis persisting after root canal treatment presents a more complex aetiological and therapeutic situation than apical periodontitis affecting teeth that have not undergone endodontic treatment. The aetiological spectrum and treatment options of persistent apical periodontitis are broader than those of teeth that have not undergone previous root canal treatment. Further, the process of decision-making regarding the management of persistent apical periodontitis is more complex and less uniform among clinicians than in the management of apical periodontitis affecting non-treated teeth (Friedman 2003). For optimum clinical management of the disease a clear understanding of the aetiology and pathogenesis of the disease is essential. Therefore, the purpose of this communication is to provide a comprehensive overview of the causes and maintenance of persistent apical periodontitis that is radiographically visualized as periapical radiolucencies which are often asymptomatic.

Intraradicular microorganisms being the essential aetiological agents of apical periodontitis (Kakehashi *et al.* 1965, Sundqvist 1976), the treatment of the disease consists of eradicating the root canal microbes or substantially reducing the microbial load and preventing re-infection by root canal filling (Nair *et al.* 2005). When the treatment is done properly, healing of the periapical lesion usually occurs with hard tissue regeneration, that is characterized by reduction of the radiolucency on follow-up radiographs (Strindberg 1956, Grahnén & Hansson 1961, Seltzer *et al.* 1963, Storms 1969, Molven 1976, Kerekes & Tronstad 1979, Molven & Halse 1988, Sjögren *et al.* 1990, 1997, Sundqvist *et al.* 1998). Nevertheless, a complete healing of calcified tissues or reduction of the apical radiolucency does not occur in all root canal-treated teeth. Such cases of non-resolving periapical radiolucencies are also referred to as endodontic failures. Periapical radiolucencies persist when treatment procedures have not reached a satisfactory standard for the control and elimination of infection. Inadequate aseptic control, poor access cavity design, missed canals, insufficient instrumentation, and leaking temporary or permanent restorations are common problems that may lead to persistent apical periodontitis (Sundqvist & Figdor 1998). Even when the most careful clinical procedures are followed, a proportion

of lesions may persist radiographically, because of the anatomical complexity of the root canal system (Hess 1921, Perrini & Castagnola 1998) with regions that cannot be debrided and obturated with existing instruments, materials and techniques (Nair *et al.* 2005). In addition, there are factors located beyond the root canal system, within the inflamed periapical tissue, that can interfere with post-treatment healing of the lesion (Nair & Schroeder 1984, Sjögren *et al.* 1988, Figdor *et al.* 1992, Nair *et al.* 1999, Nair 2003a,b).

Microbial causes

Intraradicular infection

Microscopical examination of periapical tissues removed by surgery has long been a method to detect potential causative agents of persistent apical periodontitis. Early investigations (Seltzer *et al.* 1967, Andreasen & Rud 1972, Block *et al.* 1976, Langeland *et al.* 1977, Lin *et al.* 1991) of apical biopsies had several limitations such as the use of unsuitable specimens, inappropriate methodology and criteria of analysis. Therefore, these studies did not yield relevant information about the reasons for apical periodontitis persisting as asymptomatic radiolucencies even after proper root canal treatment.

In one histological analysis (Seltzer *et al.* 1967) of persistent apical periodontitis, there was not even a mention of residual microbial infection of the root canal system as a potential cause of the lesions remaining unhealed. A histobacteriological study (Andreasen & Rud 1972) using step-serial sectioning and special bacterial stains, found bacteria in the root canals of 14% of the 66 specimens examined. Two other studies (Block *et al.* 1976, Langeland *et al.* 1977) analysed 230 and 35 periapical surgical specimens, respectively, by routine paraffin histology. Although bacteria were found in 10% and 15% of the respective biopsies, only in a single specimen in each study was intraradicular infection detected. In the remaining biopsies in which bacteria were found, the data also included those specimens in which bacteria were found as 'contaminants on the surface of the tissue'. In yet another study (Lin *et al.* 1991) 'bacteria and/or debris' was found in the root canals of 63% of the 86 endodontic surgical specimens, although it is obvious that 'bacteria and debris' cannot be equated as potential causative agents. The low reported incidence of intraradicular infections in these studies is primarily due to a methodological

inadequacy as microorganisms easily go undetected when the investigations are based on random paraffin sections alone. This has been convincingly demonstrated (Nair 1987, Nair *et al.* 1990a). Consequently, historic studies on post-treatment apical periodontitis did not consider residual intraradicular infection as an aetiological causative factor.

In order to identify the aetiological agents of asymptomatic persistent apical periodontitis by microscopy, the cases must be selected from teeth that have had the best possible root canal treatment and the radiographic lesions remain asymptomatic until surgical intervention. The specimens must be anatomically intact block-biopsies that include the apical portion of the roots and the inflamed soft tissue of the lesions. Such specimens should undergo meticulous investigation by serial or step-serial sections that are analysed using correlative light and transmission electron microscopy. A study that met these criteria and also included microbial monitoring before and during treatment (Nair *et al.* 1990a) revealed intraradicular microorganisms in six of the nine block biopsies (Fig. 1). The finding showed that the majority of root canal-treated teeth with asymptomatic apical periodontitis harboured persistent infection in the apical portion of the complex root canal system. However, the proportion of cases with persistent apical periodontitis having intraradicular infection is likely to be much higher in routine endodontic practice than the two-thirds of the nine cases reported (Nair *et al.* 1990a) for several reasons. At the light microscopic level it was possible to detect bacteria in only one of the six cases (Nair *et al.* 1990a). Microorganisms were found as a biofilm located within the small canals of apical ramifications (Fig. 1) in the root canal or in the space between the root fillings and canal wall. This demonstrates the inadequacy of conventional paraffin techniques to detect infections in apical biopsies.

The microbial status of apical root canal systems immediately after non-surgical root canal treatment was unknown. However, in a recent study (Nair *et al.* 2005), 14 of the 16 root filled mandibular molars contained residual infection in mesial roots when the treatment was completed in one-visit and includes instrumentation, irrigation with NaOCl and filling. The infectious agents were mostly located in the uninstrumented recesses of the main canals, isthmuses communicating them and accessory canals. The microbes in such untouched locations existed primarily as biofilms that were not removed by instrumentation and irrigation with NaOCl. In view of the great anatomical complexity of the root canal system, particularly of molars (Hess

1921, Perrini & Castagnola 1998) and the ecological organization of the flora into protected sessile biofilms (Costerton & Stewart 2000, Costerton *et al.* 2003) composed of microbial cells embedded in a hydrated exopolysaccharide-complex in micro-colonies (Nair 1987), it is very unlikely that an absolutely microorganism-free canal-system can be achieved by any of the contemporary root canal preparation, cleaning and root filling procedures. Then, the question arises as to why a large number of apical lesions heal after non-surgical root canal treatment. Some periapical lesions heal even when infection persists in the canals at the time of root filling (Sjögren *et al.* 1997). Although this may imply that the organisms may not survive post-treatment, it is more likely that the microbes may be present in quantities and virulence that may be sub-critical to sustain the inflammation of the periapex (Nair *et al.* 2005). In some cases such residual microbes can delay or prevent periapical healing as was the case with six of the nine biopsies studied and reported (Nair *et al.* 1990a).

On the basis of cell wall ultrastructure only Gram-positive bacteria were found (Nair *et al.* 1990a) (Fig. 2), an observation fully in agreement with the results of purely microbiological investigations of root canals of previously root filled teeth with persisting periapical lesions. Of the six specimens that contained intraradicular infections, four had one or more morphologically distinct types of bacteria and two revealed yeasts (Fig. 3). The presence of intracanal fungi in root-treated teeth with apical periodontitis was also confirmed by microbiological techniques (Waltimo *et al.* 1997, Peciuliene *et al.* 2001). These findings clearly associate *intraradicular fungi* as a potential non-bacterial, microbial cause of persistent apical lesions. Intraradicular infection can also remain within the innermost portions of infected dentinal tubules to serve as a reservoir for endodontic reinfection that might interfere with periapical healing (Shovelton 1964, Valderhaug 1974, Nagaoka *et al.* 1995, Peters *et al.* 1995, Love *et al.* 1997, Love & Jenkinson 2002).

Microbial flora of root canal-treated teeth

The endodontic microbiology of treated teeth is less understood than that of untreated infected necrotic dental pulps. This has been suggested to be a consequence of searching for non-microbial causes of a purely technical nature for lesions persistent after root canal treatments (Sundqvist & Figdor 1998). Only a small number of species has been found in the root canals of teeth that have undergone proper endodontic treatment that, on follow-up, revealed persisting,

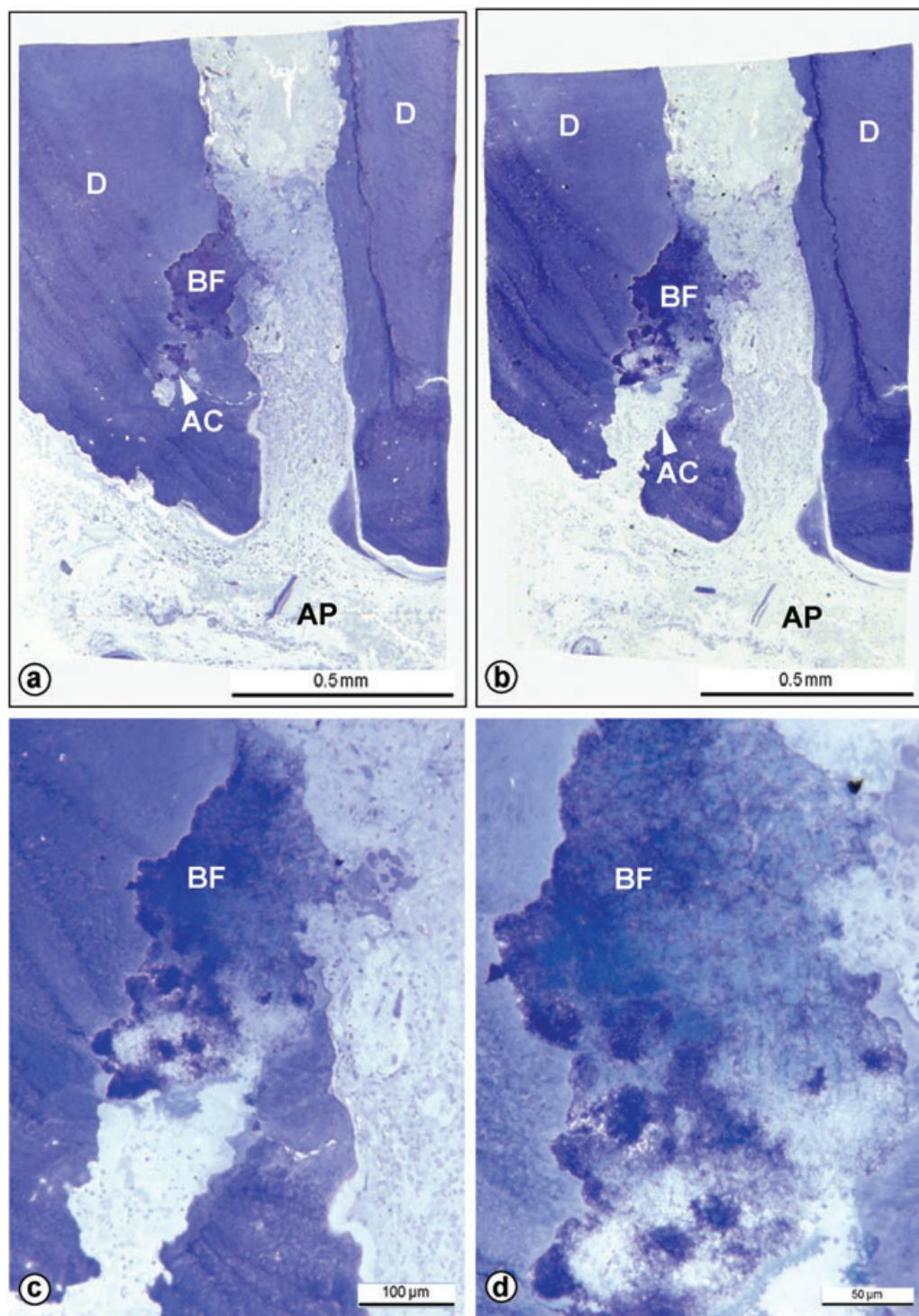

Figure 1 Light microscopic view of axial semithin sections through the surgically removed apical portion of the root with a persistent apical periodontitis. Note the adhesive biofilm (BF) in the root canal. Consecutive sections (a, b) reveal the emerging widened profile of an accessory canal (AC) that is clogged with the biofilm. The AC and the biofilm are magnified in (c) and (d) respectively. Magnifications: (a) $\times 75$, (b) $\times 70$, (c) $\times 110$, (d) $\times 300$. Adapted from Nair *et al.* (1990a).

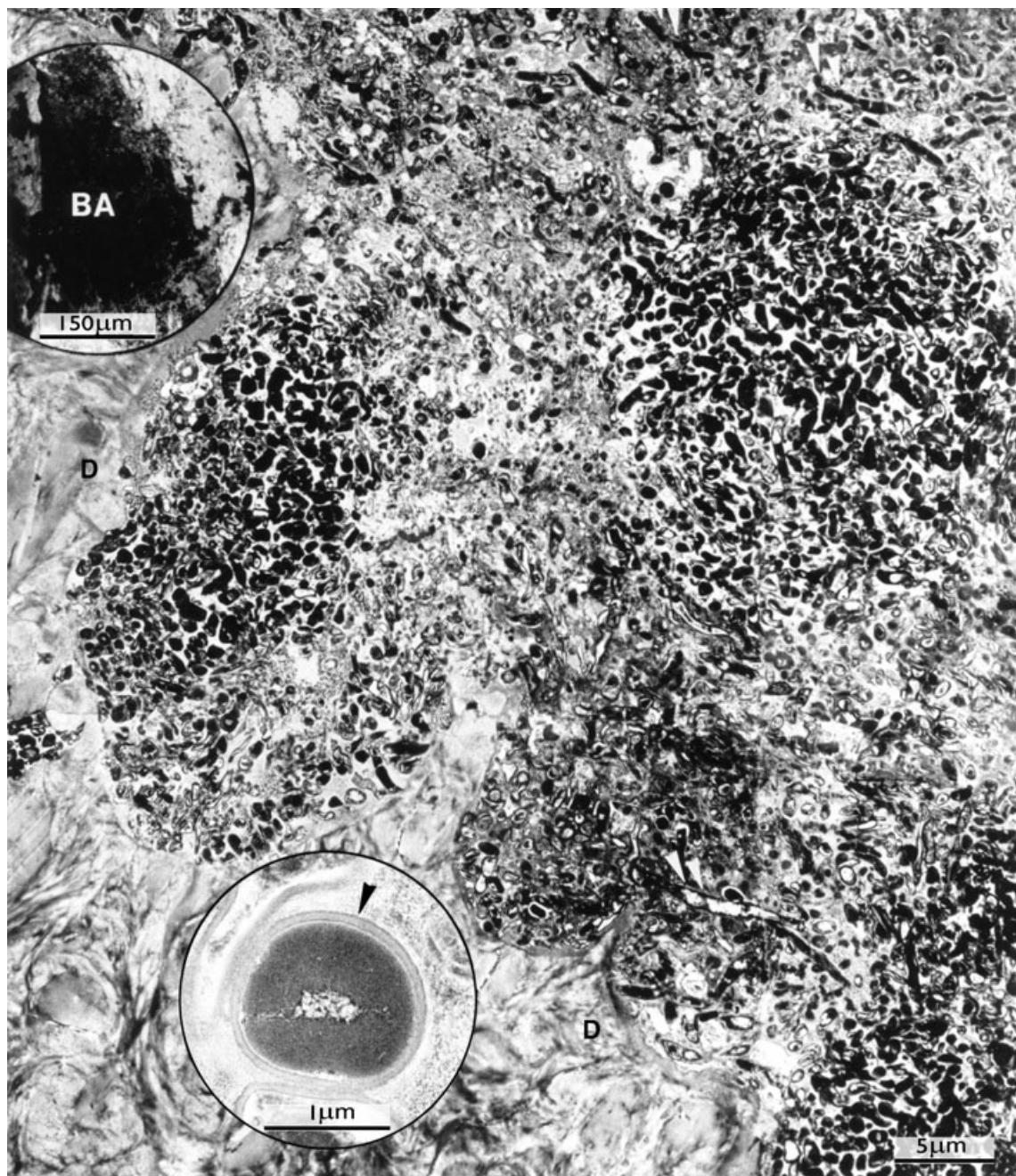

Figure 2 Transmission electron microscopic view of the biofilm (BA upper inset) illustrated in Fig. 1. Morphologically the bacterial population appears to be composed of only Gram-positive, filamentous organisms (arrowhead in lower inset). Note the distinctive Gram-positive cell wall. The upper inset is a light microscopic view of the biofilm (BA). Magnifications: $\times 3400$; insets: upper $\times 135$, lower $\times 21\,300$. From Nair *et al.* (1990a). Printed with permission from Lippincott Williams & Wilkins®.

asymptomatic periapical radiolucencies. The bacteria found in these cases are predominantly Gram-positive cocci, rods and filaments. By culture-based techniques, species belonging to the genera *Actinomyces*, *Enter-*

ococcus and *Propionibacterium* (previously *Arachnia*) are frequently isolated and characterized from such root canals (Möller 1966, Sundqvist & Reutervi^{ng} 1980, Happonen 1986, Sjögren *et al.* 1988,

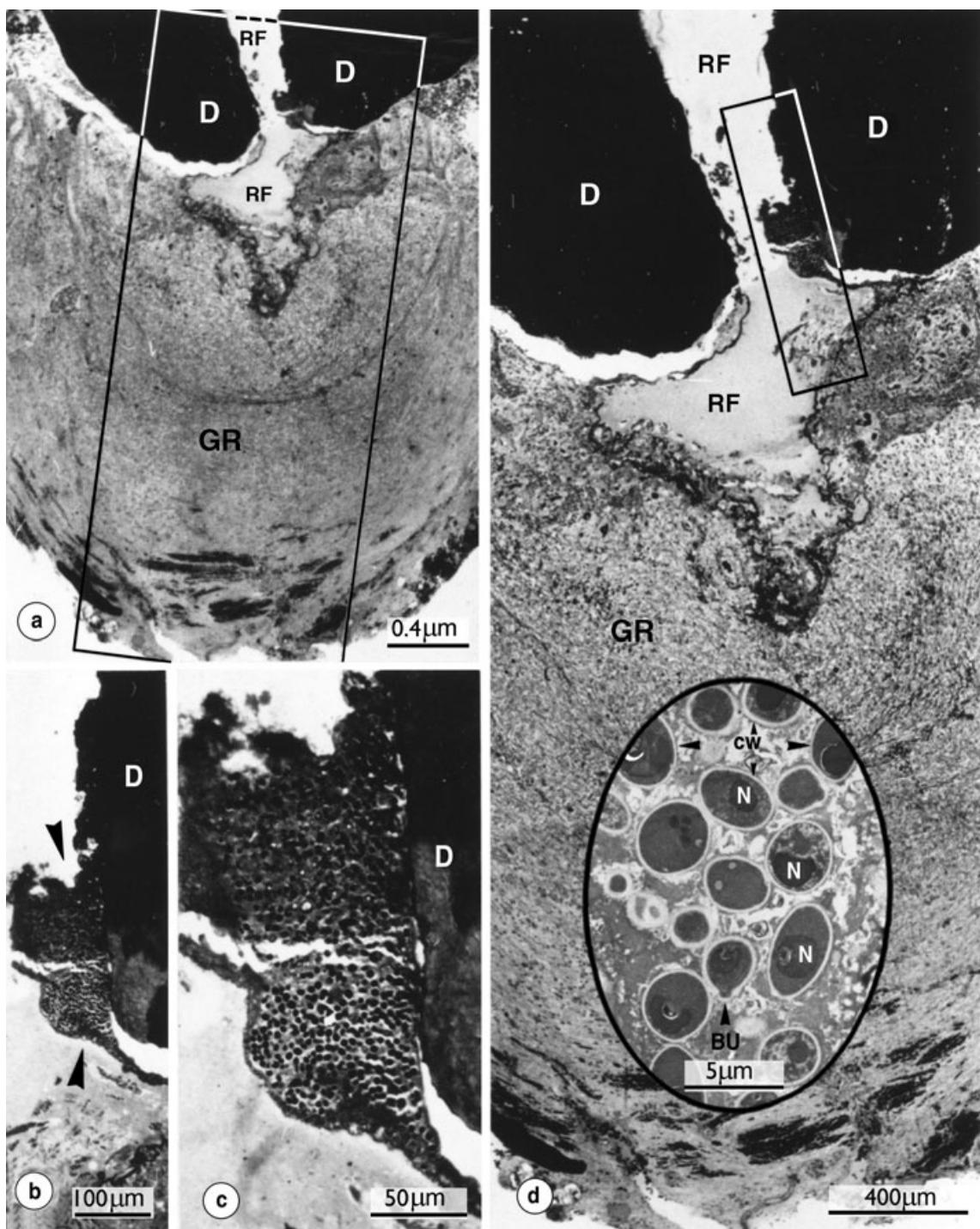

Figure 3 Fungi as a potential cause of non-healed apical periodontitis. (a) Low-power view of an axial section of a root-filled (RF) tooth with a persistent apical periodontitis (GR). The rectangular demarcated areas in (a) and (d) are magnified in (d) and (b), respectively. Note the two microbial clusters (arrowheads in b) further magnified in (c). The oval inset in (d) is a transmission electron microscopic view of the organisms. Note the electron-lucent cell wall (CW), nuclei (N) and budding forms (BU). Original magnifications: (a) $\times 5$, (b) $\times 130$, (c) $\times 330$, (d) $\times 60$, oval inset $\times 3400$. Adapted from Nair *et al.* (1990a). Printed with permission from Lippincott Williams & Wilkins[®].

Fukushima *et al.* 1990, Molander *et al.* 1998, Sundqvist *et al.* 1998, Hancock *et al.* 2001, Pinheiro *et al.* 2003). The presence of *Enterococcus faecalis* in cases of persistent apical periodontitis is of particular interest because it is rarely found in infected but untreated root canals (Sundqvist & Figdor 1998). *Enterococcus faecalis* is the most consistently reported organism from such former cases, with a prevalence ranging from 22% to 77% of cases analysed (Möller 1966, Molander *et al.* 1998, Sundqvist *et al.* 1998, Peciuliene *et al.* 2000, Hancock *et al.* 2001, Pinheiro *et al.* 2003, Siqueira & Rôcas 2004, Fouad *et al.* 2005). The organism is resistant to most of the intracanal medicaments, and can tolerate (Byström *et al.* 1985) a pH up to 11.5, which may be one reason why this organism survives antimicrobial treatment with calcium hydroxide dressings. This resistance occurs probably by virtue of its ability to regulate internal pH with an efficient proton pump (Evans *et al.* 2002). *Enterococcus faecalis* can survive prolonged starvation (Figdor *et al.* 2003). It can grow as monoinfection in treated canals in the absence of synergistic support from other bacteria (Fabricius *et al.* 1982a). Therefore, *E. faecalis* is regarded as being a very recalcitrant microbe among the potential aetiological agents of persistent apical periodontitis. However, the presence of *E. faecalis* in cases of persistent apical periodontitis is not a universal observation. This is because one microbial culture (Cheung & Ho 2001) and a molecular based (Rolph *et al.* 2001) study, in which the presence of *E. faecalis* in such cases was investigated, failed to detect the organism. Further, the prevalence of *E. faecalis* was found to be 22% and 77%, respectively, of cases analysed by two molecular techniques (Siqueira & Rôcas 2004, Fouad *et al.* 2005). In this context the long reported correlation between the prevalence of enterococci in root canals of primary and retreatment cases and that in other oral sites, such as gingival sulcus and tonsils, of the same patients, is worth noting (Engström 1964). The enterococci may be opportunistic organisms that populate exposed root filled canals from elsewhere in the mouth (Fouad *et al.* 2005). Therefore, in spite of the current focus of attention, it still remains to be shown, in controlled studies, that *E. faecalis* is the pathogen of significance in most cases of non-healing apical lesions after endodontic treatment (Nair 2004).

Microbiological (Möller 1966, Waltimo *et al.* 1997) and correlative electron microscopic (Nair *et al.* 1990a) studies have shown the presence of yeasts (Fig. 3) in canals of root filled teeth with unresolved apical periodontitis. *Candida albicans* is the most frequently

isolated fungus from root filled teeth with apical periodontitis (Molander *et al.* 1998, Sundqvist *et al.* 1998).

Extraradicular infection

Actinomycosis

Actinomycosis is a chronic, granulomatous, infectious disease in humans and animals caused by the genera *Actinomyces* and *Propionibacterium* (McGhee *et al.* 1982). The aetiological agent of bovine actinomycosis, *Actinomyces bovis*, was the first species to be identified (Harz 1879). The disease in cattle, known as 'lumpy jaw' or 'big head disease', is characterized by extensive bone rarefaction, swelling of the jaw, suppuration and fistulation. The causative agents were described as non-acid fast, non-motile, Gram-positive organisms revealing characteristic branching filaments that end in clubs or hyphae. Because of the morphological appearance these organisms were considered fungi and the taxonomy of *Actinomyces* remained controversial for more than a century. The intertwining filamentous colonies are often called 'sulphur granules' because of their appearance as yellow specks in exudates. On careful crushing, the tiny clumps of branching microorganisms with radiating filaments in pus, give a 'starburst appearance' which prompted Harz (1879) to coin the name *Actinomyces* or 'ray fungus'. Four years later *Actinomyces israelii* was isolated from humans in pure culture, characterized and its pathogenicity in animals demonstrated (Wolff & Israel 1891). Many researchers, nevertheless, considered the human and bovine isolates as identical. However, *A. bovis* and *A. israelii* are now classified as two distinct bacterial species and in natural infections the former is restricted to animals and the latter to humans.

Human actinomycosis is clinically divided into cervicofacial, thoracic and abdominal forms. About 60% of the cases occur in the cervicofacial region, 20% in the abdomen and 15% in the thorax (Kapsimalis & Garrington 1968, Oppenheimer *et al.* 1978). The most common species isolated from humans is *A. israelii* (Wolff & Israel 1891), which is followed by *Propionibacterium propionicum* (Buchanan & Pine 1962), *Actinomyces naeslundii* (Thompson & Lovestedt 1951), *Actinomyces viscosus* (Howell *et al.* 1965) and *Actinomyces odontolyticus* (Batty 1958) in descending order.

Periapical actinomycosis (Fig. 4) is a cervicofacial form of actinomycosis. The endodontic infections are generally a sequel to caries. *Actinomyces israelii* is a commensal of the oral cavity and can be isolated from tonsils, dental plaque, periodontal pockets and carious

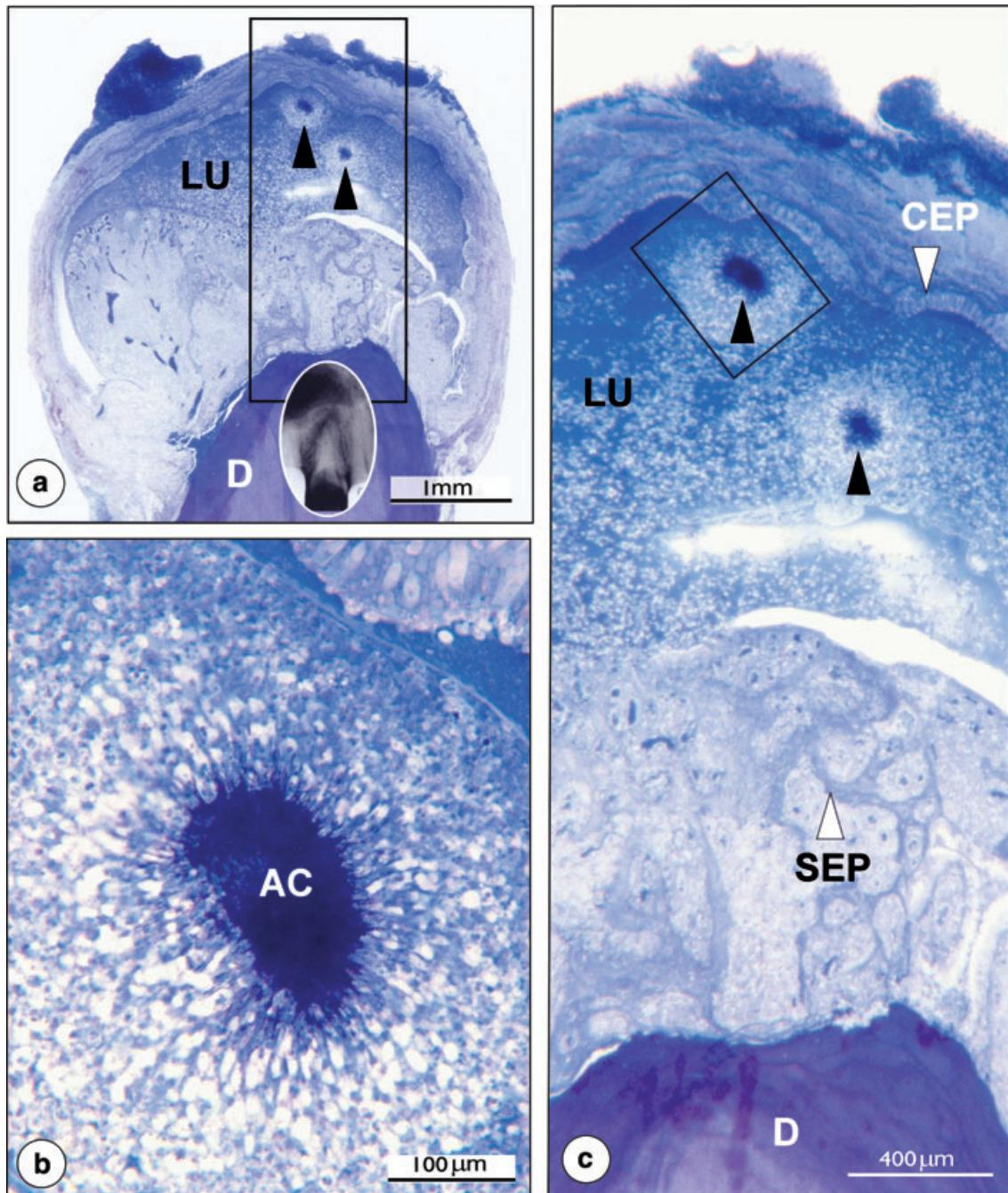

Figure 4 An actinomyces-infected periapical pocket cyst affecting a human maxillary first premolar (radiographic inset). The cyst is lined with ciliated columnar (CEP) and stratified squamous (SEP) epithelia. The rectangular block in (a) is magnified in (c). The typical 'ray-fungus' type of actinomycotic colony (AC in b) is a magnification of the one demarcated in (c). Note the two black arrow-headed, distinct actinomycotic colonies within the lumen (LU). Original magnifications: (a) $\times 20$, (b) $\times 60$, (c) $\times 210$. From P.N.R. Nair et al. *Oral Surgery, Oral Medicine, Oral Pathology, Oral Radiology and Endodontics* 94: 485–93, 2002.

lesions (Sundqvist & Reutervi^g 1980). Most of the publications on periapical actinomycosis are case reports and have been reviewed (Browne & O'Riordan

1966, Samanta et al. 1975, Weir & Buck 1982, Martin & Harrison 1984, Nair & Schroeder 1984, Sakellariou 1996). Although periapical actinomycosis is considered

to be rare (Nair & Schroeder 1984), it may not be so infrequent (Monteleone 1963, Hylton *et al.* 1970, Sakellariou 1996). The data on the frequency of periapical actinomycosis among apical periodontitis lesions are scarce. A microbiological control study revealed actinomycotic involvement in two of the 79 endodontically treated cases (Byström *et al.* 1987). A histological analysis showed the presence of characteristic actinomycotic colonies (Fig. 5) in two of the 45 investigated lesions (Nair & Schroeder 1984). An identification and aetiological association of the species involved can be established only through laboratory culturing (Sundqvist & Reuterving 1980) of the organisms, molecular techniques and by experimental induction of the lesion in susceptible animals (Figdor *et al.* 1992). However, the strict growth requirements of *A. israelii* make isolation in pure culture difficult. A histopathological diagnosis has generally been reached on the basis of demonstration of typical colonies (Nair & Schroeder 1984) and by specific immunohistochemical staining of such colonies (Sundqvist & Reuterving 1980, Happonen *et al.* 1985). Today, an unequivocal identification of the organism can be achieved by molecular methods. The characteristic light microscopic feature of an actinomycotic colony is the presence of an intensely dark staining, Gram and PAS positive, core with radiating peripheral filaments (Fig. 5) that gives the typical 'star burst' or 'ray fungus' appearance. Ultrastructurally (Nair & Schroeder 1984, Figdor *et al.* 1992), the centre of the colony consists of a very dense aggregation of branching filamentous organisms held together by an extracellular matrix (Fig. 5). Several layers of PMN usually surround an actinomycotic colony.

Because of the ability of the actinomycotic organisms to establish extraradicularly, they can perpetuate the inflammation at the periapex even after proper root canal treatment. Therefore, periapical actinomycosis is important in endodontics (Sundqvist & Reuterving 1980, Nair & Schroeder 1984, Happonen *et al.* 1985, Happonen 1986, Sjögren *et al.* 1988, Nair *et al.* 1999). *Actinomyces israelii* and *P. propionicum* are consistently isolated and characterized from the periapical tissue of teeth, which did not respond to proper non-surgical endodontic treatment (Happonen 1986, Sjögren *et al.* 1988). A strain of *A. israelii*, isolated from a case of failed endodontic treatment and grown in pure culture, was inoculated into subcutaneously implanted tissue cages in experimental animals. Typical actinomycotic colonies were formed within the experimental host tissue. This would implicate *A. israelii* as a potential

aetiological factor of persistent apical periodontitis following root canal treatment. *Actinomyces* have been shown to possess a hydrophobic cell surface property, Gram-positive cell wall surrounded by a fuzzy outer coat through which fimbriae-like structures protrude (Figdor & Davies 1997). These may help the cells to aggregate into cohesive colonies (Figdor *et al.* 1992). The properties that enable these bacteria to establish in the periapical tissues are not fully understood, but appear to involve the ability to build cohesive colonies that enables them to escape host defence systems (Figdor *et al.* 1992). *Propionibacterium propionicum* is known to be pathogenic and associated with actinomycotic infections. But the mechanism of pathogenicity of the organism has not yet been explained.

Other extraradicular microbes

Apical periodontitis has long been considered to be a dynamic defence enclosure against unrestrained invasion of microorganisms into periradicular tissues (Kronfeld 1939, Nair 1997). It is, therefore, conceivable that microorganisms generally invade extraradicular tissues during expanding and exacerbating phases of the disease process. Based on classical histology (Harndt 1926) there has been a consensus of opinion that 'solid granuloma' may not harbour infectious agents within the inflamed periapical tissue, but microorganisms are consistently present in the periapical tissue of cases with clinical signs of exacerbation, abscesses and draining sinuses. This has been substantiated by more modern correlative light and transmission electron microscopic investigations (Nair 1987).

However, in the late 1980s, there was a resurgence of the concept of extraradicular microbes in apical periodontitis (Tronstad *et al.* 1987, 1990, Iwu *et al.* 1990, Wayman *et al.* 1992) with the controversial suggestion that extraradicular infections are the cause of many failed endodontic treatments; such cases would not be amenable to a non-surgical approach but would require apical surgery and/or systemic medications. Several species of bacteria have been reported to be present at extraradicular locations of lesions described as 'asymptomatic periapical inflammatory lesions... refractory to endodontic treatment' (Tronstad *et al.* 1987). However, five of the eight patients had 'long-standing fistulae to the vestibule...' (Tronstad *et al.* 1987), a clear sign of abscessed apical periodontitis draining by fistulation. Obviously the microbial samples were obtained from periapical abscesses that always contain microbes and not from asymptomatic periapical lesions persisting after proper

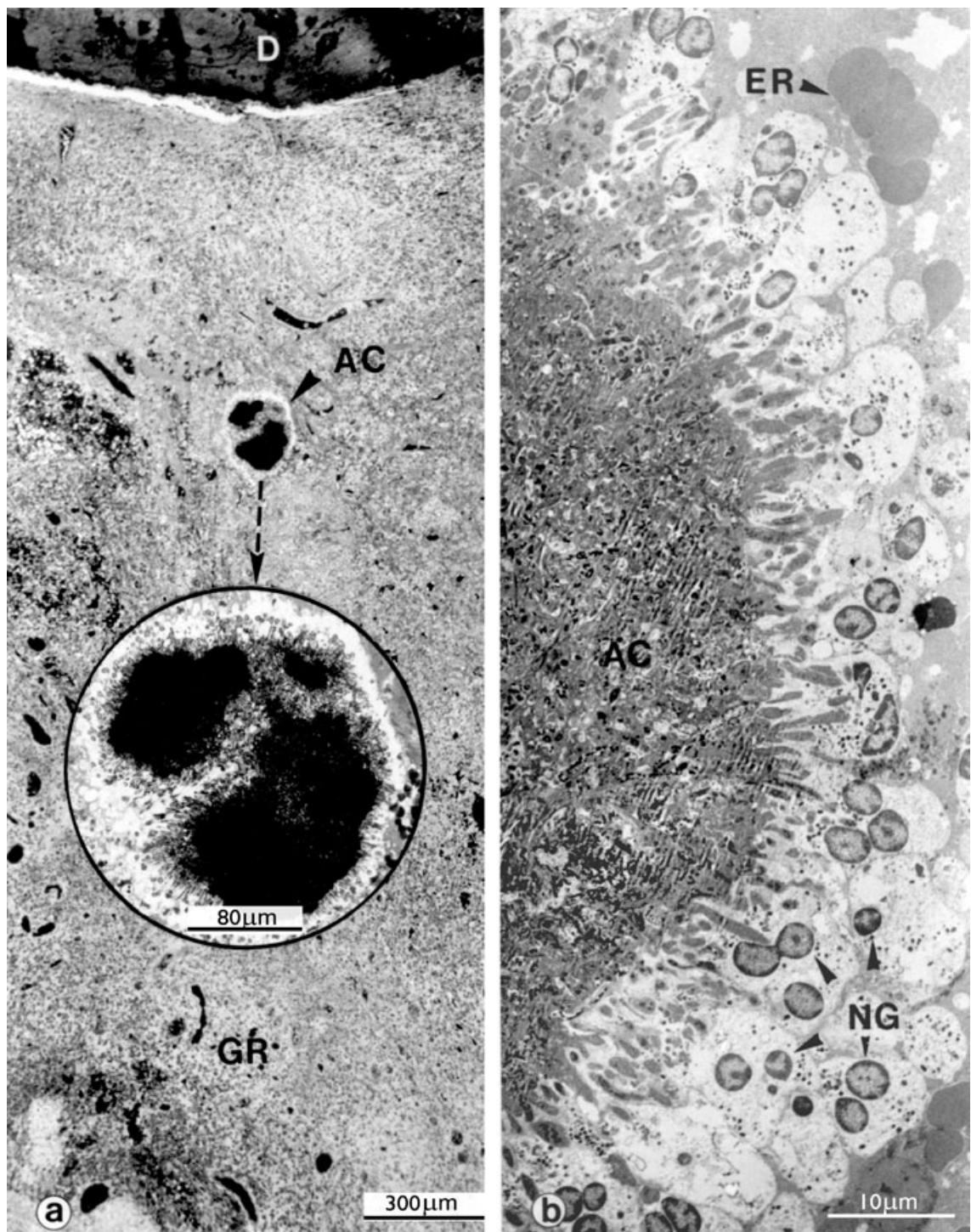

Figure 5 Periapical actinomycosis. Note the presence of an actinomycotic colony (AC) in the body of a human apical periodontitis lesion (GR) revealing typical 'starburst' appearance (inset in a). The transmission electron microscopic montage (b) shows the peripheral area of the colony with filamentous organisms surrounded by few layers of neutrophilic granulocytes (NG). D, dentine; ER, erythrocytes. Original magnifications: (a) $\times 70$; inset $\times 250$; (b) $\times 2200$. Adapted from Nair & Schroeder (1984). Printed with permission from Lippincott Williams & Wilkins[®].

endodontic treatment. Other publications also show serious deficiencies. In one (Iwu *et al.* 1990), the 16 periapical specimens studied were collected 'during normal periapical curettage, apicectomy or [during the procedure of] retrograde filling'. Of the 58 specimens that were investigated in another (Wayman *et al.* 1992), '29 communicated with the oral cavity through vertical root fractures or fistulas'. Further, the specimens were obtained during routine surgery and were 'submitted by seven practitioners'. An appropriate methodology is essential and in these studies (Tronstad *et al.* 1987, Iwu *et al.* 1990, Wayman *et al.* 1992) unsuitable cases were selected for investigation or the sampling was not performed with the utmost stringency needed to avoid bacterial contamination (Möller 1966).

Microbial contamination of periapical samples is generally believed to occur from the oral cavity and other extraneous sources. Even if such 'extraneous contaminations' are avoided, contamination of periapical tissue samples with microbes from the infected root canal remains a problem. This is because microorganisms generally live at the apical foramen (Fig. 6) of teeth with persistent apical periodontitis (Nair *et al.* 1990a, 1999) and also of those that have not undergone root canal treatment (Nair 1987). Here microbes can be easily dislodged during surgery and the sampling procedures. Tissue samples contaminated with *intraradicular* microbes may be reported positive for the presence of an *extraradicular* infection. This is probably the reason behind the repeated reporting of bacteria in the periapical tissue of asymptomatic persistent apical lesions by microbial culture (Abou-Rass & Bogen 1997, Sunde *et al.* 2002) and molecular techniques (Gatti *et al.* 2000, Sunde *et al.* 2000) in spite of using strict aseptic sampling procedures.

Although there is an understandable enthusiasm with molecular techniques, they seem less suitable to solve the problem of extraradicular infection. Apart from the unavoidable contamination of the samples with *intraradicular* microbes, the DNA-based molecular genetic analysis: (1) does not differentiate between viable and non-viable organisms, (2) does not distinguish between microbes and their structural elements in phagocytes from extracellular microorganisms in periapical tissues and (3) exaggerates the findings by PCR amplification.

In summary, extraradicular infections do occur in: (i) exacerbating apical periodontitis lesions (Nair 1987), (ii) periapical actinomycosis (Sundqvist & Reutervig 1980, Nair & Schroeder 1984, Happonen *et al.* 1985, Happonen 1986, Sjögren *et al.* 1988), (iii) association

with pieces of infected root dentine that may be displaced into the periapex during root canal instrumentation (Holland *et al.* 1980, Yusuf 1982) or having been cut off from the rest of the root by massive apical resorption (Valderhaug 1974, Laux *et al.* 2000) and (iv) infected periapical cysts (Fig. 4), particularly in periapical pocket cysts with cavities open to the root canal (Nair 1987, Nair *et al.* 1996, 1999). These situations are quite compatible (Nair 1997, Bergenholtz & Spångberg 2004) with the long-standing and still valid concept that solid granuloma generally do not harbour microorganisms. Therefore, the main target of treatment of persistent apical periodontitis should be the microorganisms located within the complex apical root canal system.

Extraradicular viruses

A series of publications appeared recently (Sabeti *et al.* 2003a,b,c, Sabeti & Slots 2004) that report the presence of certain viruses in inflamed periapical tissues with the suggestion of an 'etio-pathogenic relationship' to apical periodontitis. The findings were reviewed in another publication even before some of the original works appeared in print (Slots *et al.* 2003). It is almost impossible to provide controls for such claims because the reported viruses are present in almost all humans in latent form from previous primary infections. The possibility that the periapical inflammatory process activates the viruses, existing in latent form, cannot be excluded.

Non-microbial causes

Cystic apical periodontitis

The question as to whether or not periapical cysts heal after non-surgical root canal treatment has been long-standing. Oral surgeons are of opinion that cysts do not heal and should be removed by surgery. Many endodontists, on the other hand, hold the view that majority of cysts heal after endodontic treatment. This conflict of opinion is probably an outcome of the reported high incidence of cysts among apical periodontitis and the reported high 'success rate' of root canal treatments. There have been several studies on the prevalence of radicular cysts among human apical periodontitis (Table 1). The recorded incidence of cysts among apical periodontitis lesions varies from 6% to 55%. Apical periodontitis cannot be differentially diagnosed into cystic and non-cystic lesions based on radiographs alone (Priebe *et al.* 1954, Baumann & Rossman 1956,

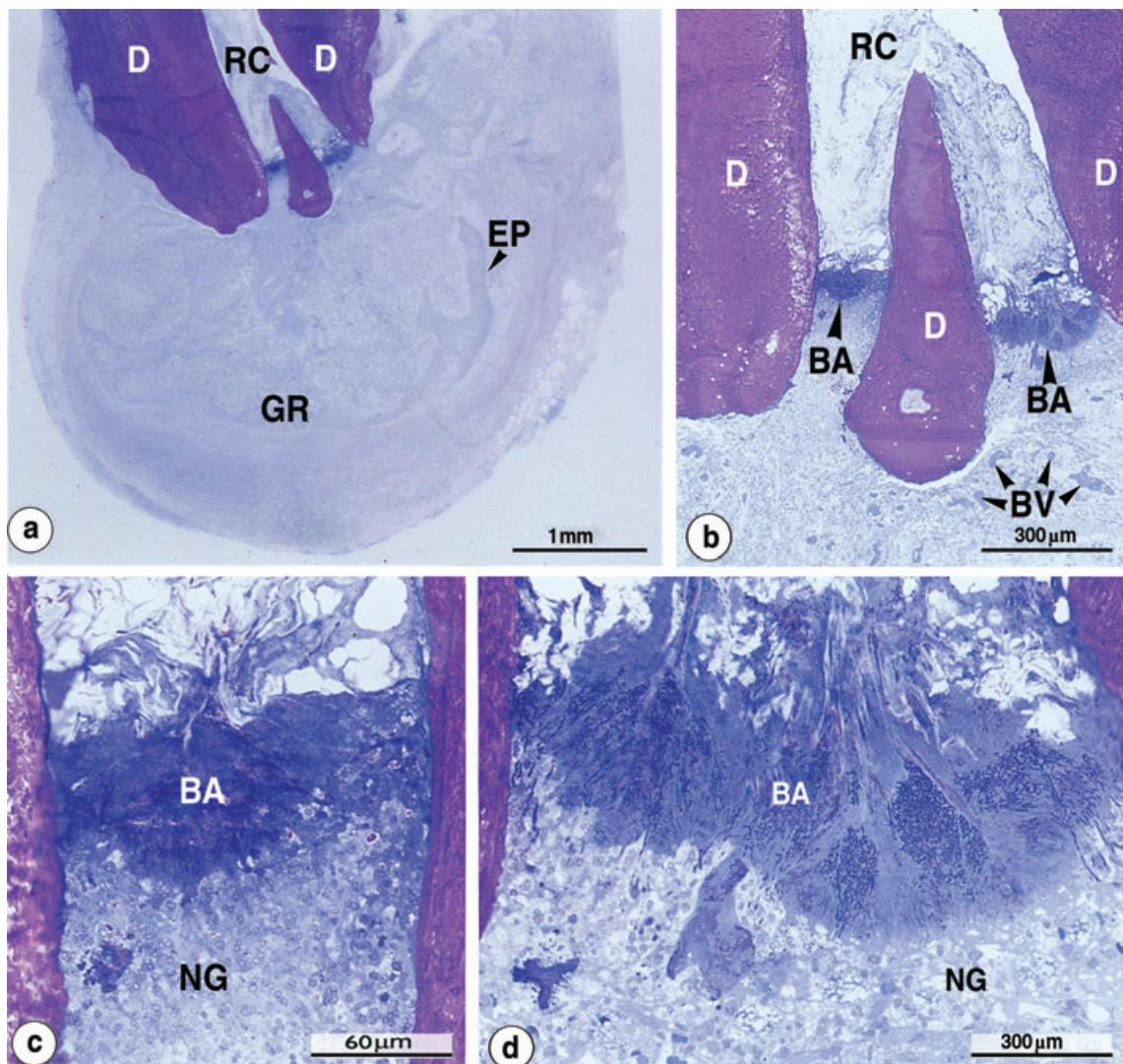

Figure 6 Well-entrenched biofilm at the apical foramen of a tooth affected with apical periodontitis (GR). The apical delta in (a) is magnified in (b). The canal ramifications on the left and right in (b) are magnified in (c) and (d), respectively. Note the strategic location of the bacterial clusters (BA) at the apical foramina. The bacterial mass appears to be held back by a wall of neutrophilic granulocytes (NG). Obviously, any surgical and/or microbial sampling procedures of the periapical tissue would contaminate the sample with the intraradicular flora. EP, epithelium. Original magnifications: (a) $\times 20$, (b) $\times 65$, (c, d) $\times 350$. (From P.N.R. Nair, Pathology of the periapex. In: Cohen S, Burns RC, eds. Pathways of the Pulp. St Louis, MO, USA, 2002; Reprinted with permission from Mosby[®].

Wais 1958, Linenberg *et al.* 1964, Bhaskar 1966, Lalonde 1970, Mortensen *et al.* 1970). A correct histopathological diagnosis of periapical cysts is possible only through serial sectioning or step-serial sectioning of the lesions removed *in toto*. The vast discrepancy in the reported incidence of periapical cysts is probably due to the difference in the interpretation of the sections. Histopathological diagnosis based on random or limited number of serial sections, usually

leads to the incorrect categorization of epithelialized lesions as radicular cysts. This was clearly shown in a study using meticulous serial sectioning (Nair *et al.* 1996) in which an overall 52% of the lesions ($n = 256$) were found to be epithelialized but only 15% were actually periapical cysts. In routine histopathological diagnosis, the structure of a radicular cyst in relation to the root canal of the affected tooth has not been taken into account. As apical biopsies

Table 1 The incidence of radicular cysts among apical periodontitis lesions

Reference	Cysts (%)	Granuloma (%)	Others (%)	Total lesions (n)
Sommer <i>et al.</i> (1966)	6	84	10	170
Block <i>et al.</i> (1976)	6	94	—	230
Sonnabend & Oh (1966)	7	93	—	237
Winstock (1980)	8	83	9	9804
Linenberg <i>et al.</i> (1964)	9	80	11	110
Wais (1958)	14	84	2	50
Patterson <i>et al.</i> (1964)	14	84	2	501
Nair <i>et al.</i> (1996)	15	50	35	256
Simon (1980)	17	77	6	35
Stockdale & Chandler (1988)	17	77	6	1108
Lin <i>et al.</i> (1991)	19	—	81	150
Nobuhara & Del Rio (1993)	22	59	19	150
Baumann & Rossman (1956)	26	74	—	121
Mortensen <i>et al.</i> (1970)	41	59	—	396
Bhaskar (1966)	42	48	10	2308
Spatafore <i>et al.</i> (1990)	42	52	6	1659
Lalonde & Luebke (1968)	44	45	11	800
Seltzer <i>et al.</i> (1967)	51	45	4	87
Priebe <i>et al.</i> (1954)	55	45	—	101

obtained by curettage do not include root-tips of the diseased teeth, structural reference to the root canals of the affected teeth is not possible. Histopathological diagnostic laboratories and publications based on retrospective reviewing of such histopathological reports sustain the notion that nearly half of all apical periodontitis are cysts.

An endodontic 'success rate' of 85–90% has been recorded by investigators (Staub 1963, Kerekes & Tronstad 1979, Sjögren *et al.* 1990). However, the histological status of an apical radiolucent lesion at the time of treatment is unknown to the clinician who is also unaware of the differential diagnosis of the 'successful' and 'failed' cases. Nevertheless, purely based on deductive logic, the great majority of cystic lesions should heal in order to account for the 'high success rate' after endodontic treatment and the reported 'high histopathological incidence' of radicular cysts. As orthograde root canal treatment removes much of the infectious material from the root canal and prevents reinfection by filling, a periapical pocket cyst (Fig. 7) may heal after such treatment (Simon 1980, Nair *et al.* 1993, 1996). But a true cyst (Fig. 8) is *self-sustaining* (Nair *et al.* 1993) by virtue of its tissue dynamics and independence of the presence or absence of irritants in the root canal (Simon 1980).

The therapeutic significance of the structural difference between apical true cysts and pocket cysts should also be considered. The aim of root canal treatment is the elimination of infection from the root canal and the prevention of reinfection by root filling. Periapical pocket cysts, particularly the smaller ones, may heal after root canal therapy (Simon 1980). A true cyst is *self-sustaining* as the lesion is no longer dependent on the presence or absence of root canal infection (Simon 1980, Nair *et al.* 1996). Therefore, the true cysts, particularly the large ones, are less likely to be resolved by non-surgical root canal treatment. This has been reported in a long-term radiographic follow-up (Fig. 9) of a case and subsequent histological analysis of the surgical block-biopsy (Nair *et al.* 1993). It can be argued that the prevalence of cysts in persistent apical periodontitis should be substantially higher than that in primary apical periodontitis. However, this remains to be clarified by research based on a statistically reliable number of specimens. Limited investigations (Nair *et al.* 1990a, 1993, 1999) on 16 histologically reliable block biopsies of persistent apical periodontitis revealed two cystic specimens (13%), which is higher than the 9% of true cysts observed in a large study (Nair *et al.* 1996) on mostly primary apical periodontitis lesions. The two distinct histological categories of periapical cysts and the low prevalence of cystic lesions among apical periodontitis would question the rationale of disproportionate application of apical surgery based on unfounded radiographic diagnosis of apical lesions as cysts, and the widely held belief that majority of cysts heal after non-surgical root canal treatment. Nevertheless, clinicians must recognize the fact that the cysts can sustain apical periodontitis post-treatment, and consider the option of apical surgery, particularly when previous attempts at non-surgical retreatment have not resulted in healing (Nair 2003b).

Cholesterol crystals

Although the presence of cholesterol crystals in apical periodontitis lesions has long been observed to be a common histopathological feature, its aetiological significance to failed root canal treatments has not yet been fully appreciated (Nair 1999). Cholesterol (Taylor 1988) is a steroid lipid that is present in abundance in all 'membrane-rich' animal cells. Excess blood level of cholesterol is suspected to play a role in atherosclerosis as a result of its deposition in the vascular walls (Yeagle 1988, 1991). Deposition of cholesterol crystals in tissues and organs can cause ailments such as otitis

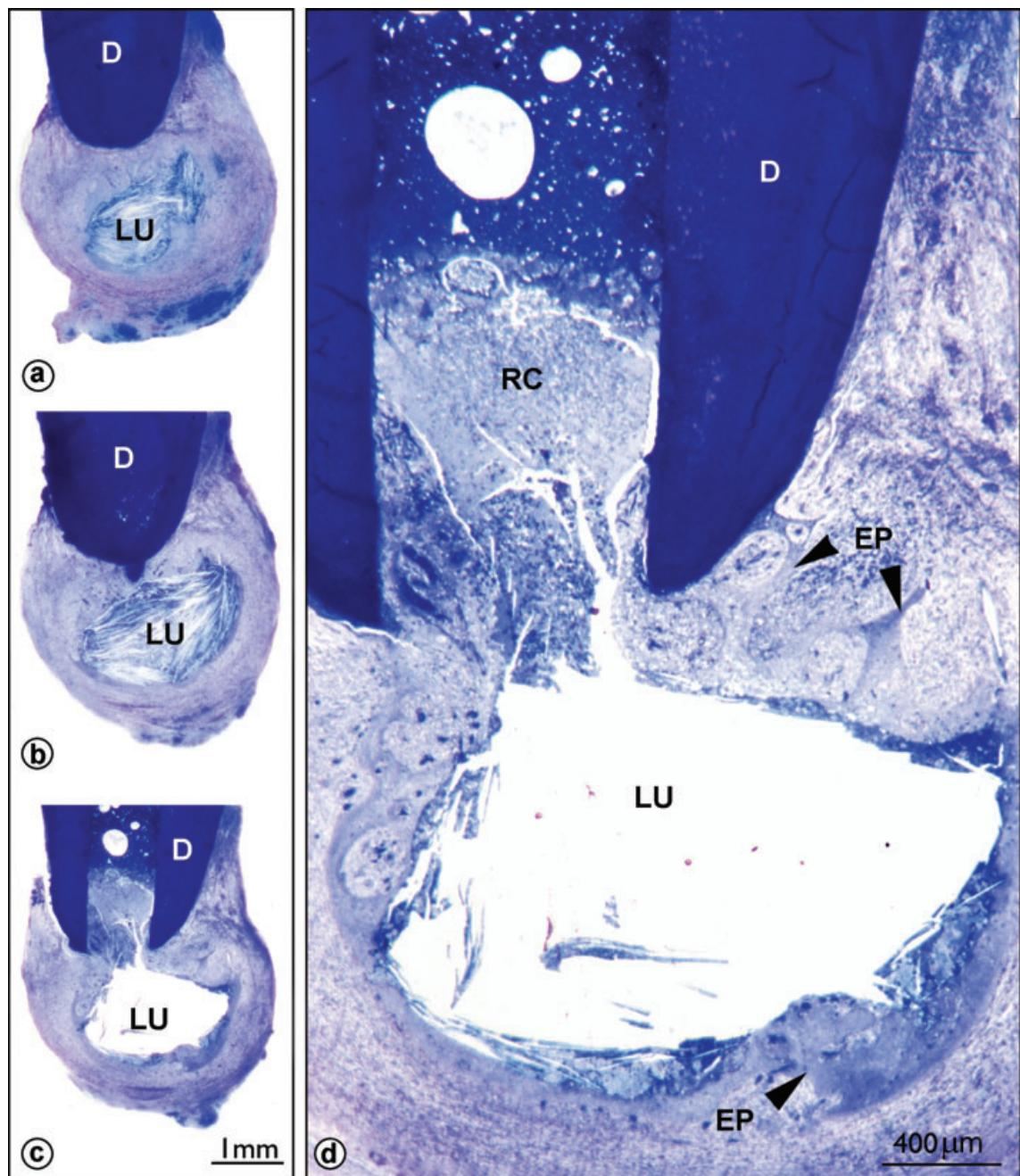

Figure 7 Structure of an apical pocket cyst. (a, b) Axial sections passing peripheral to the root canal give the false impression of a cystic lumen (LU) completely enclosed in epithelium. Sequential section (c) passing through the axial plane of the root canal clearly reveals the continuity of the cystic lumen (LU) with the root canal (RC in d). The apical foramen and the cystic lumen (LU) of the section (c) are magnified in (d). Note the pouch-like lumen (LU) of the pocket cyst, with the epithelium (EP) forming a collar at the root apex. D, Dentin (a–c $\times 15$; d $\times 50$). From Nair (2003a).

media and the 'pearly tumour' of the cranium (Anderson 1996). Accumulation of cholesterol crystals occurs in apical periodontitis lesions (Shear 1963, Bhaskar

1966, Browne 1971, Trott *et al.* 1973, Nair *et al.* 1993) with clinical significance in endodontics (Nair *et al.* 1993, Nair 1998). In histopathological sections,

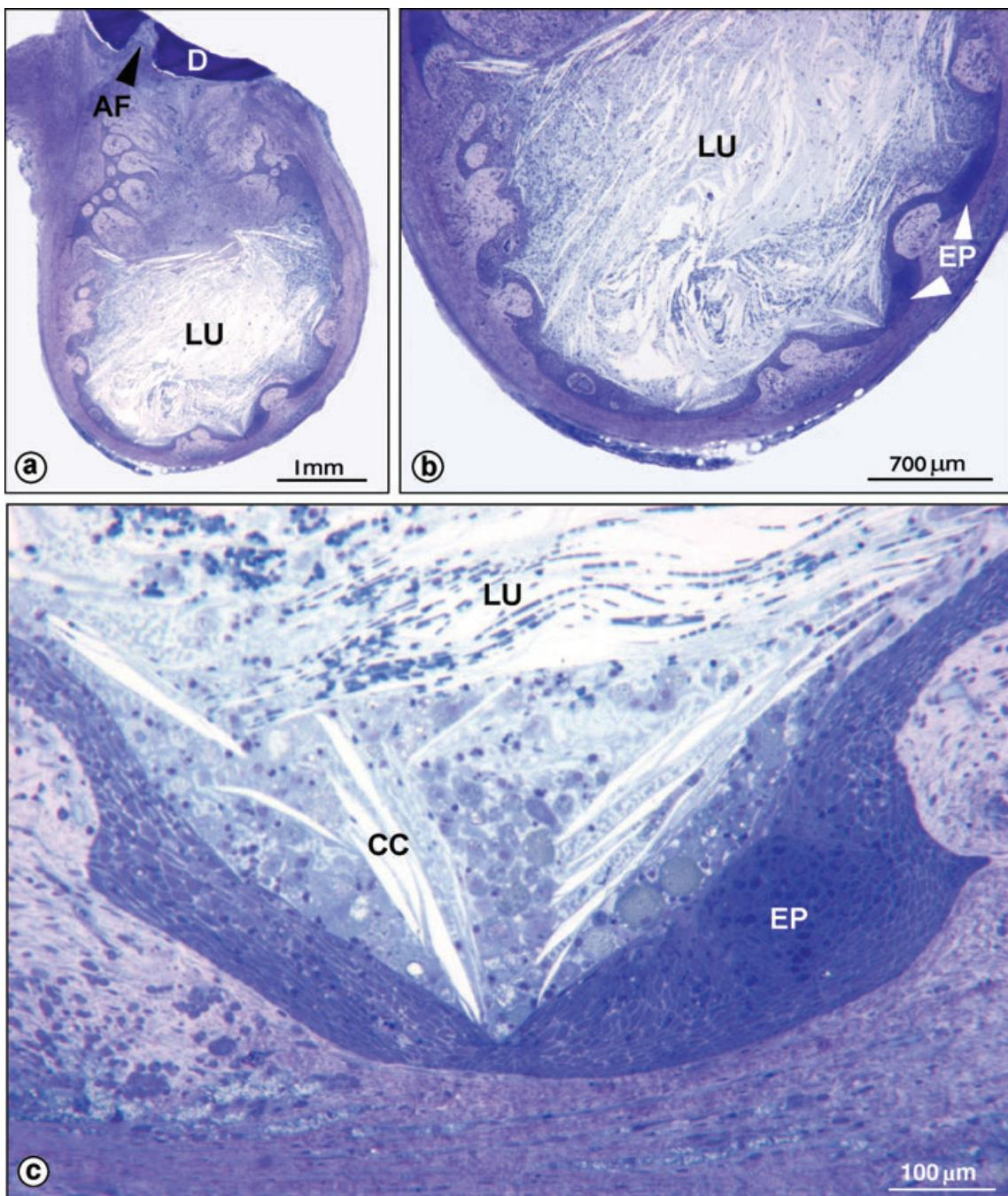

Figure 8 Structure of an apical true cyst. (a) Photomicrograph of an axial section passing through the apical foramen (AF). The lower half of the lesion and the epithelium (EP in b) are magnified in (b) and (c), respectively. Note the cystic lumen (LU) with cholesterol clefts (CC) completely enclosed in epithelium (EP), with no communication to the root canal. (a, $\times 15$; b, $\times 30$; c, $\times 180$). From Nair (2003a). Reprinted with permission from Elsevier[®].

such deposits of cholesterol appear as narrow elongated clefts because the crystals dissolve in fat solvents used for the tissue processing and leave behind the spaces

they occupied as clefts (Fig. 10). The incidence of cholesterol clefts in apical periodontitis varies from 18% to 44% of such lesions (Shear 1963, Browne 1971,



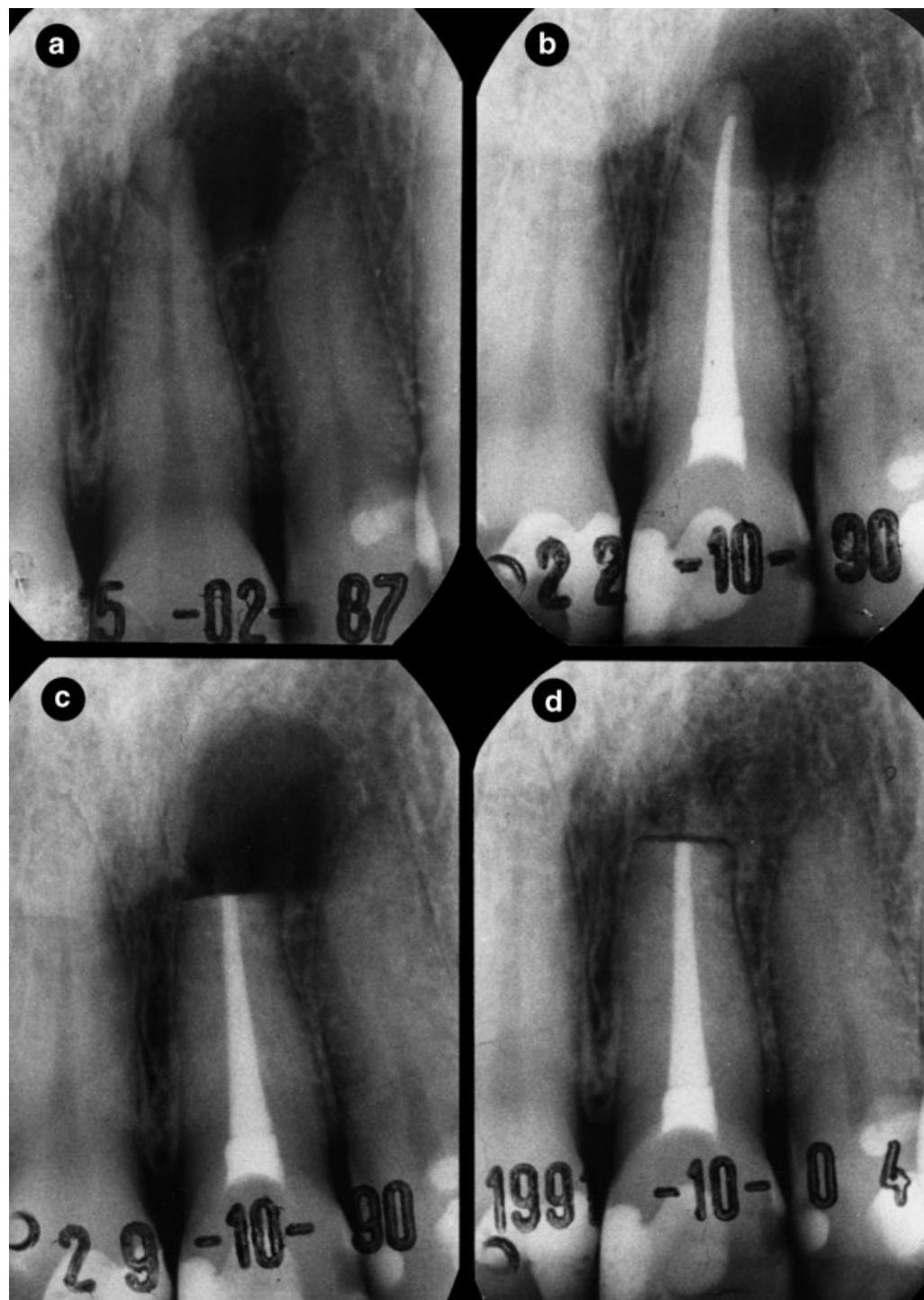

Figure 9 Longitudinal radiographs (a–d) of a periapically affected central maxillary incisor of a 37-year-old woman for a period of 4 years and 9 months. Note the large radiolucent asymptomatic lesion before (a), 44 months after root-filling (b), and immediately after periapical surgery (c). The periapical area shows distinct bone healing (d) after 1 year postoperatively. Histopathological examination of the surgical specimen by modern tissue processing and step-serial sectioning technique confirmed that the lesion was a true radicular cyst that also contained cholesterol clefts. Selected radiographs from Nair *et al.* (1993).



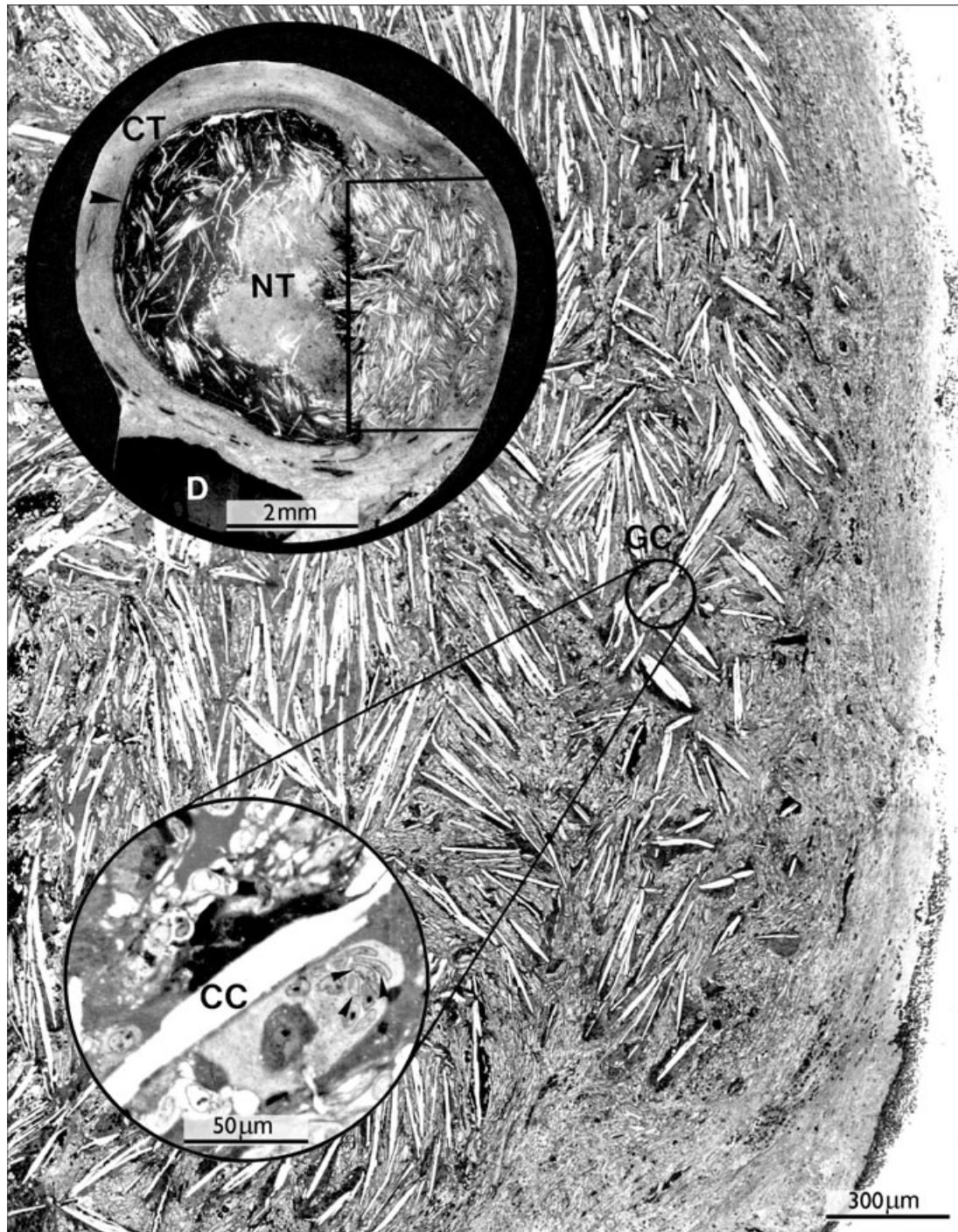

Figure 10 Cholesterol crystals and cystic condition of apical periodontitis as potential causes persistent apical periodontitis. Overview of a histological section (upper inset) of an asymptomatic apical radiolucent (Fig. 9) lesion that persisted after non-surgical root canal treatment. Note the vast number of cholesterol clefts (CC) surrounded by giant cells (GC) of which a selected one with several nuclei (arrowheads) is magnified in the lower inset. D = dentine, CT = connective tissue, NT = necrotic tissue. Original magnifications: $\times 68$; upper inset $\times 11$; lower inset $\times 412$. From Nair (1999). Printed with permission from *Australian Endodontic Journal*.

Trott *et al.* 1973). The crystals are believed to be formed from cholesterol released by: (i) disintegrating erythrocytes of stagnant blood vessels within the lesion (Browne 1971), (ii) lymphocytes, plasma cells and macrophages which die in great numbers and disintegrate in chronic periapical lesions, and (iii) the circulating plasma lipids (Shear 1963). All these sources may contribute to the concentration and crystallization of cholesterol in periapical area. Nevertheless, locally dying inflammatory cells may be the major source of cholesterol as a result of its release from disintegrating membranes of such cells in long-standing lesions (Seltzer 1988, Nair *et al.* 1993).

Cholesterol crystals are intensely sclerogenic (Abdulla *et al.* 1967, Bayliss 1976). They induce granulomatous lesions in dogs (Christianson 1939), mice (Spain *et al.* 1959, Adams *et al.* 1963, Abdulla *et al.* 1967, Adams & Morgan 1967, Bayliss 1976) and rabbits (Hirsch 1938, Spain *et al.* 1959, Spain & Aristizabal 1962). In an experimental study that specifically investigated the potential association of cholesterol crystals and non-resolving apical periodontitis lesions (Nair *et al.* 1998), pure cholesterol crystals were placed in Teflon cages that were implanted subcutaneous in guinea-pigs. The cage contents were retrieved after 2, 4 and 32 weeks of implantation and processed for light and electron microscopy. The cages revealed (Fig. 11) delicate soft connective tissue that grew in through perforations on the cage wall. The crystals were densely surrounded by numerous macrophages and multinucleate giant cells forming a well circumscribed area of tissue reaction. The cells, however, were unable to eliminate the crystals during an observation period of 8 months. The accumulation of macrophages and giant cells around cholesterol crystals suggests that the crystals induced a typical foreign-body reaction (Coleman *et al.* 1974, Nair *et al.* 1990b, Sjögren *et al.* 1995).

The macrophages and giant cells that surround cholesterol crystals are not only unable to degrade the crystalline cholesterol but are major sources of apical inflammatory and bone resorptive mediators. Bone resorbing activity of cholesterol-exposed macrophages due to enhanced expression of IL-1 α has been experimentally shown (Sjögren *et al.* 2002). Accumulation of cholesterol crystals in apical periodontitis lesions (Fig. 10) can adversely affect post-treatment healing of the periapical tissues as has been shown in a long-term longitudinal follow-up of a case in which it was concluded that 'the presence of vast numbers of cholesterol crystals ... would be sufficient to sustain

the lesion indefinitely' (Nair *et al.* 1993). The evidence from the general literature reviewed (Nair 1999) is clearly in support of that assumption. Therefore, accumulation of cholesterol crystals in apical periodontitis lesions can prevent healing of periapical tissues after non-surgical root canal treatment, as such retreatment cannot remove the tissue irritating cholesterol crystals that exist outside the root canal system.

Foreign bodies

Foreign materials trapped in periapical tissue during and after endodontic treatment (Nair *et al.* 1990b, Koppang *et al.* 1992) can perpetuate apical periodontitis persisting after root canal treatment. Materials used in non-surgical root canal treatment (Nair *et al.* 1990b, Koppang *et al.* 1992) and certain food particles (Simon *et al.* 1982) can reach the periapex, induce a foreign body reaction that appears radiolucent and remain asymptomatic for several years (Nair *et al.* 1990b).

Gutta-percha

The most frequently used root canal filling material is gutta-percha in the form of cones. The widely held view that it is biocompatible and well tolerated by human tissues is inconsistent with the clinical observation that extruded gutta-percha is associated with delayed healing of the periapex (Strindberg 1956, Seltzer *et al.* 1963, Kerekes & Tronstad 1979, Nair *et al.* 1990b, Sjögren *et al.* 1990). Large pieces of gutta-percha are well encapsulated in collagenous capsules (Fig. 12), but fine particles of gutta-percha induce an intense, localized tissue response (Fig. 13), characterized by the presence of macrophages and giant cells (Sjögren *et al.* 1995). The congregation of macrophages around the fine particles of gutta-percha is important for the clinically observed impairment in the healing of apical periodontitis when teeth are root filled with excess material. Gutta-percha cones contaminated with tissue irritating materials can induce a foreign body reaction at the periapex. In an investigation on nine asymptomatic apical periodontitis lesions that were removed as surgical block biopsies and analysed by correlative light and electron microscopy, one biopsy revealed the involvement of contaminated gutta-percha (Nair *et al.* 1990b). The radiolucency grew in size but remained asymptomatic for a decade of post-treatment follow-up (Fig. 14). The lesion was characterized by the presence of vast numbers of multinucleate giant cells with

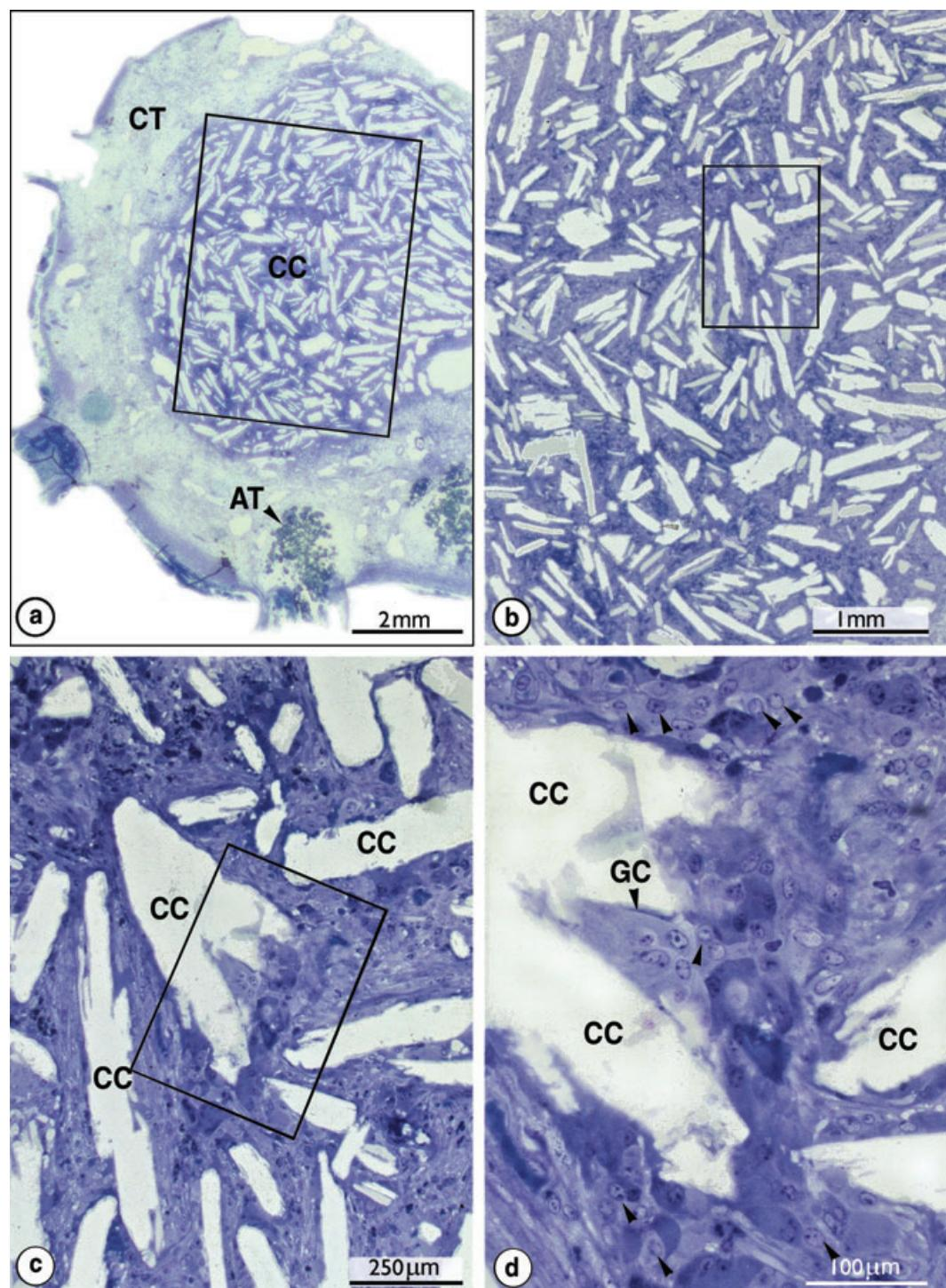

Figure 11 Photomicrograph (a) of guinea-pig tissue reaction to aggregates of cholesterol crystals after an observation period of 32 weeks. The rectangular demarcated areas in (a), (b) and (c) are magnified in (b), (c) and (d), respectively. Note that rhomboid clefts left by cholesterol crystals (CC) surrounded by giant cells (GC) and numerous mononuclear cells (arrowheads in d). AT = adipose tissue, CT = connective tissue. Original magnifications: (a) $\times 10$, (b) $\times 21$, (c) $\times 82$ and (d) $\times 220$. From Nair (1999). Printed with permission from *Australian Endodontic Journal*.

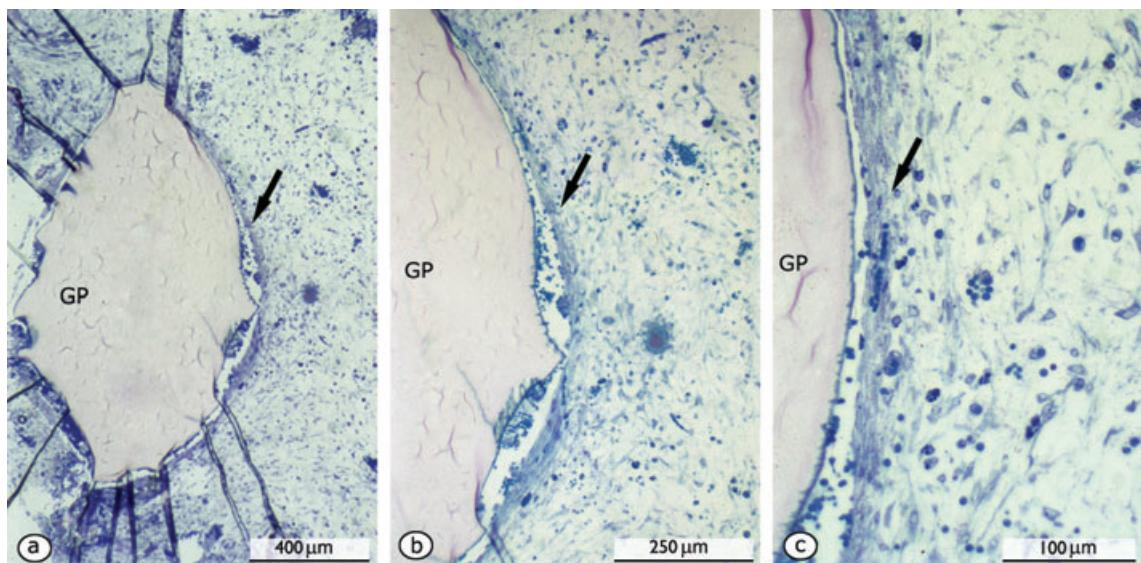

Figure 12 Guinea-pig tissue reaction to gutta-percha (GP) by 1 month after subcutaneous implantation (a). Large pieces of gutta-percha are well encapsulated by collagen fibres that run parallel to the surface of the gutta-percha particle. The interface of the gutta-percha particle and the host tissue (arrow) is magnified in stages in (b) and (c). The gap between the implant and the collagen capsule is artefactual. Note the non-inflamed, healthy soft delicate connective tissue. Original magnifications: (a) $\times 42$, (b) $\times 80$, (c) $\times 200$. From Nair (2003b).

birefringent inclusion bodies (Fig. 15). In transmission electron microscope the birefringent bodies were highly electron dense (Fig. 16). An X-ray microanalysis of the inclusion bodies using scanning transmission electron microscope (STEM) revealed the presence of magnesium and silicon (Fig. 17). These elements are presumably the remnants of a talc-contaminated gutta-percha that protruded into the periapex and had been resorbed during the follow-up period.

Other plant materials

Vegetable food particles, particularly leguminous seeds (pulses), and materials of plant origin that are used in endodontics can get lodged in the periapical tissue before and/or during the treatment procedures and prevent healing of the lesion. *Oral pulse granuloma* is a distinct histopathological entity (King 1978). The lesions are also referred to as the giant cell hyaline angiopathy (Dunlap & Barker 1977, King 1978), vegetable granuloma (Harrison & Martin 1986) and food-induced granuloma (Brown & Theaker 1987). Pulse granuloma has been reported in lungs (Head 1956), stomach walls and peritoneal cavities (Sherman & Moran 1954). Experimental lesions have been induced in animals by intratracheal, intraperitoneal

and submucous introduction of leguminous seeds (Knoblich 1969, Talacko & Radden 1988b). Periapical pulse granuloma are associated with teeth damaged by caries and with the antecedence of endodontic treatment (Simon *et al.* 1982, Talacko & Radden 1988a). Pulse granuloma are characterized by the presence of intensely iodine and PAS positive hyaline rings or bodies surrounded by giant cells and inflammatory cells (Mincer *et al.* 1979, Simon *et al.* 1982, Talacko & Radden 1988a,b). Leguminous seeds are the most frequently involved vegetable food material in such granulomatous lesions. This indicates that certain components in pulses such as antigenic proteins and mitogenic phytohaemagglutinins may be involved in the pathological tissue response (Knoblich 1969). The pulse granuloma are clinically significant because particles of vegetable food materials can reach the periapical tissue via root canals of teeth exposed to the oral cavity by trauma, carious damage or by endodontic procedures (Simon *et al.* 1982).

Apical periodontitis developing against particles of predominantly cellulose-containing materials that are used in endodontic practice (White 1968, Koppang *et al.* 1987, 1989, Sedgley & Messer 1993) has been denoted as *cellulose granuloma*. The cellulose in plant materials is a granuloma-inducing agent (Knoblich

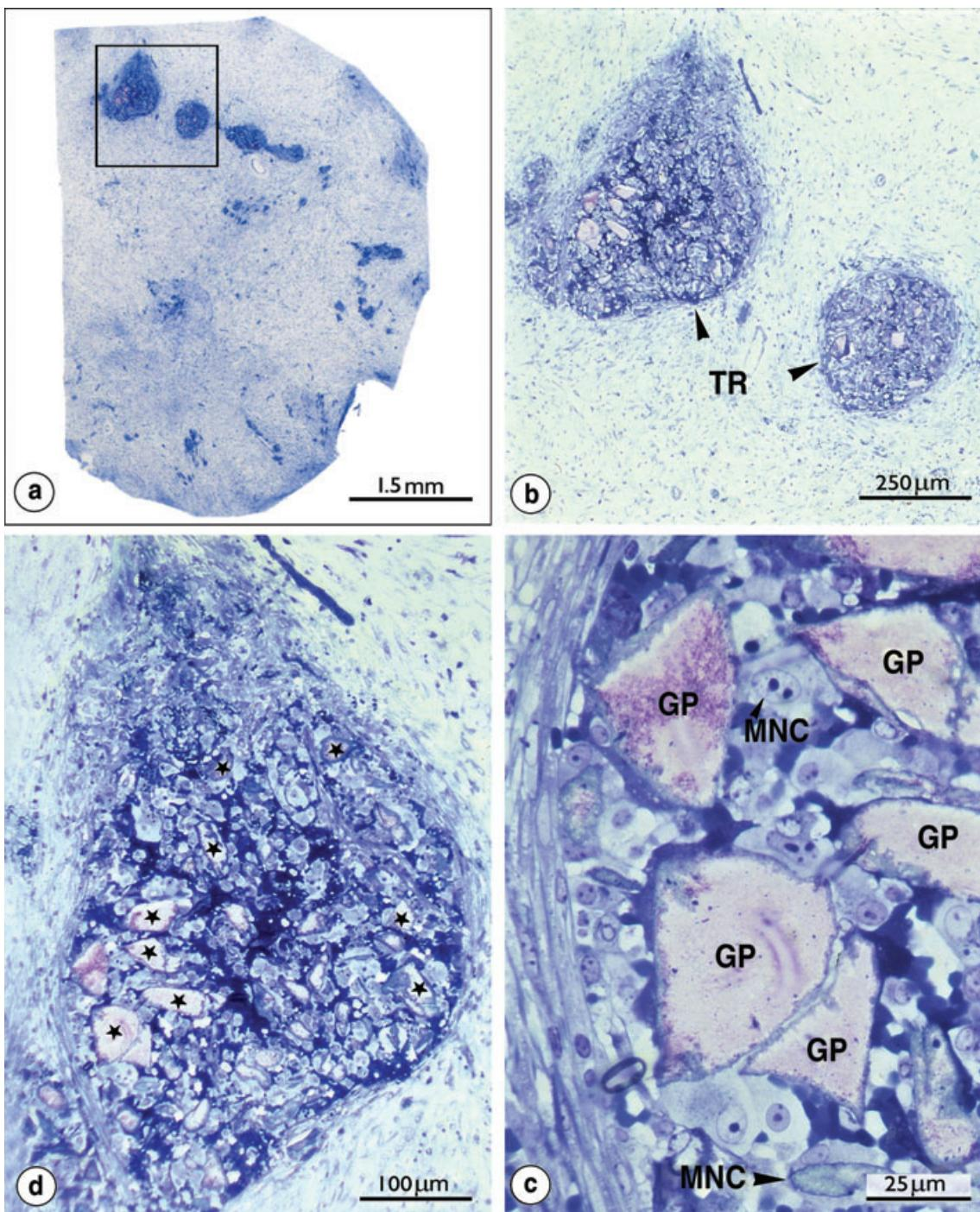

Figure 13 Disintegrated gutta-percha as potential cause of persistent apical periodontitis. As clusters of fine particles (a) they induce intense circumscribed tissue reaction (TR) around. Note that the fine particles of gutta-percha (*in c, GP in d) are surrounded by numerous mononuclear cells (MNC). Original magnifications: (a) $\times 20$, (b) $\times 80$, (c) $\times 200$, (d) $\times 750$. From Nair (2003b).

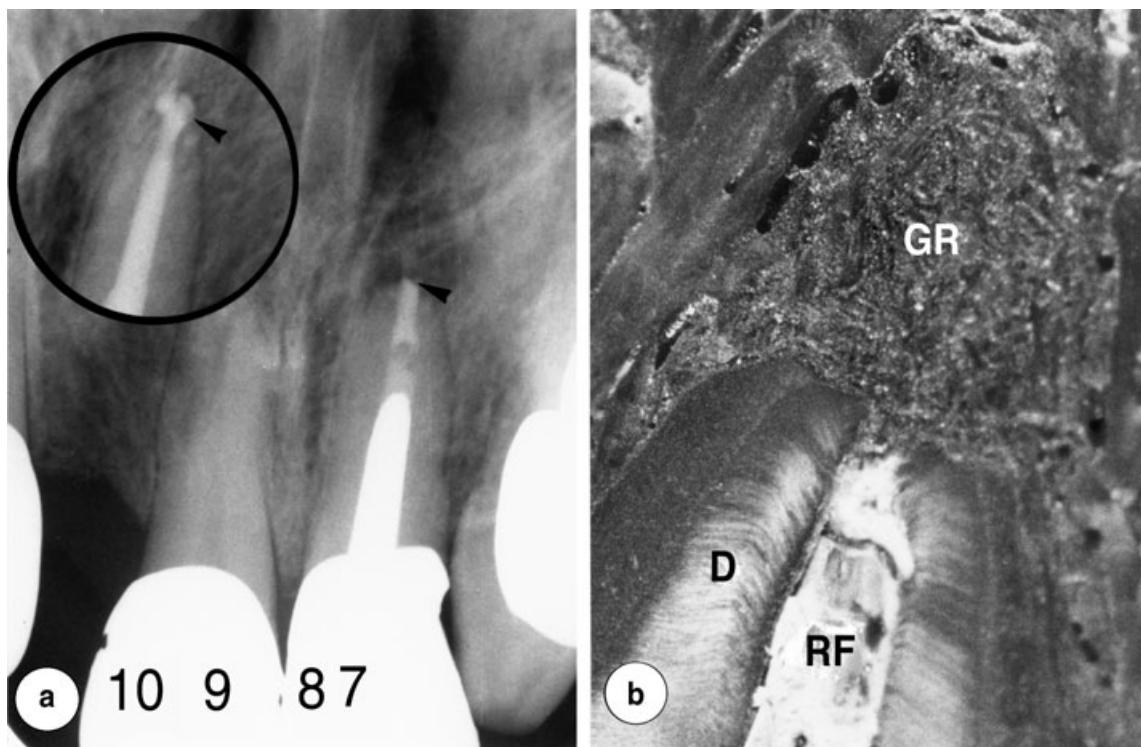

Figure 14 Two longitudinal radiographs (inset and a) of a root filled and peripherally affected left central maxillary incisor of a 54-year-old man. The first radiograph (inset) taken immediately after root filling in 1977 shows a small excess filling that protrudes into the periapex (arrowhead in inset). Note the excess filling has disappeared in the radiograph taken 10 years later (arrowhead in a) and shortly before surgery was performed. The apical block-biopsy removed by surgery does not show any excess filling as is evident from the macrophotograph of the decalcified and axially subdivided piece of the biopsy (b). RF, root filling, D, dentine, GR, granuloma. Original magnification (b) $\times 10$. From Nair *et al.* (1990b). Printed with permission from Lippincott Williams & Wilkins[®].

1969). Endodontic *paper points* (Fig. 18) are utilized for microbial sampling and drying of root canals. Sterile and medicated *cotton wool* has been used as an apical seal. Particles of these materials can dislodge or get pushed into the periapical tissue (White 1968) so as to induce a foreign body reaction at the periapex. The resultant clinical situation may be a 'prolonged, extremely troublesome and disconcerted course of events' (White 1968). Presence of cellulose fibres in periapical biopsies with a history of previous endodontic treatment has been reported (Koppang *et al.* 1987, 1989, Sedgley & Messer 1993). The endodontic paper points and cotton wool consists of cellulose that cannot be degraded by human body cells. They remain in tissues for long periods of time (Sedgley & Messer 1993) and induce a foreign body reaction around them. The particles, in polarized light, are birefringent due to the regular structural arrangement of the molecules within cellulose (Koppang *et al.* 1989). Infected paper points

can protrude through the apical foramen (Fig. 18) and allow a biofilm to grow around it. This will sustain and even intensify the apical periodontitis after root canal treatment eventually leading to a failure of treatment.

Other foreign materials

They include amalgam, endodontic sealants and calcium salts derived from peripherally extruded $\text{Ca}(\text{OH})_2$. In a histological and X-ray microanalytical investigation of 29 apical biopsies 31% of the specimens were found to contain materials compatible with amalgam and endodontic sealer components (Koppang *et al.* 1992).

Scar tissue healing

There is evidence (Penick 1961, Bhaskar 1966, Seltzer *et al.* 1967, Nair *et al.* 1999) that unresolved periapical radiolucencies may occasionally be due to healing of

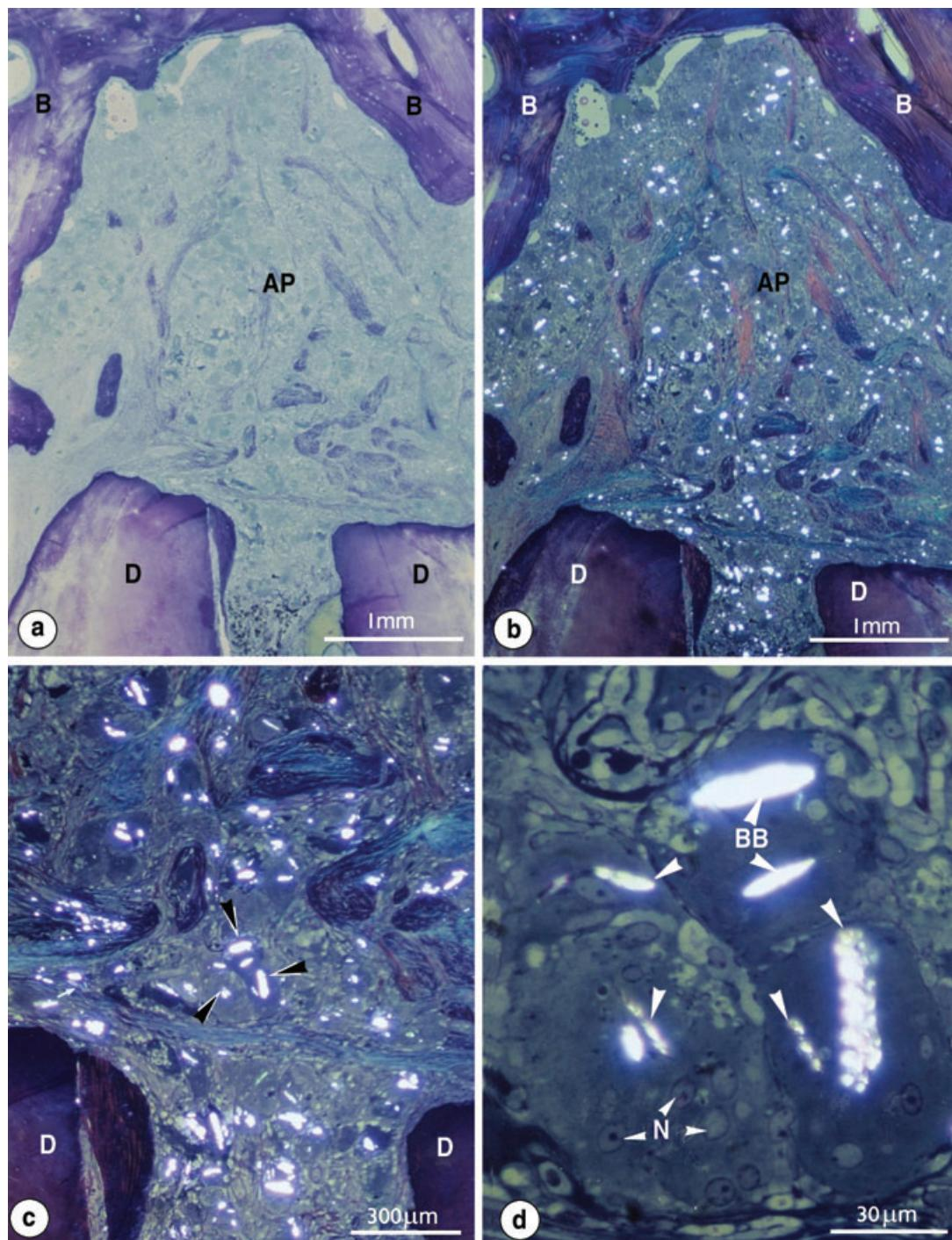

Figure 15 Talc-contaminated gutta-percha as a potential cause of non-healing apical periodontitis. Note the apical periodontitis (AP) characterized by foreign-body giant cell reaction to gutta-percha cones contaminated with talc (a). The same field when viewed in polarized lights (b). Note the birefringent bodies distributed throughout the lesion (b). The apical foramen is magnified in (c) and the dark arrow-headed cells in (c) are further enlarged in (d). Note the birefringence (BB) emerging from slit-like inclusion bodies in multinucleated (N) giant cells. B, bone; D, dentine. Magnifications: (a, b) $\times 25$; (c) $\times 66$; (d) $\times 370$. From P.N.R. Nair, Pathology of apical periodontitis. In: Ørstavik D, Pitt Ford TR, eds. Essential Endodontontology. Oxford, 1998.

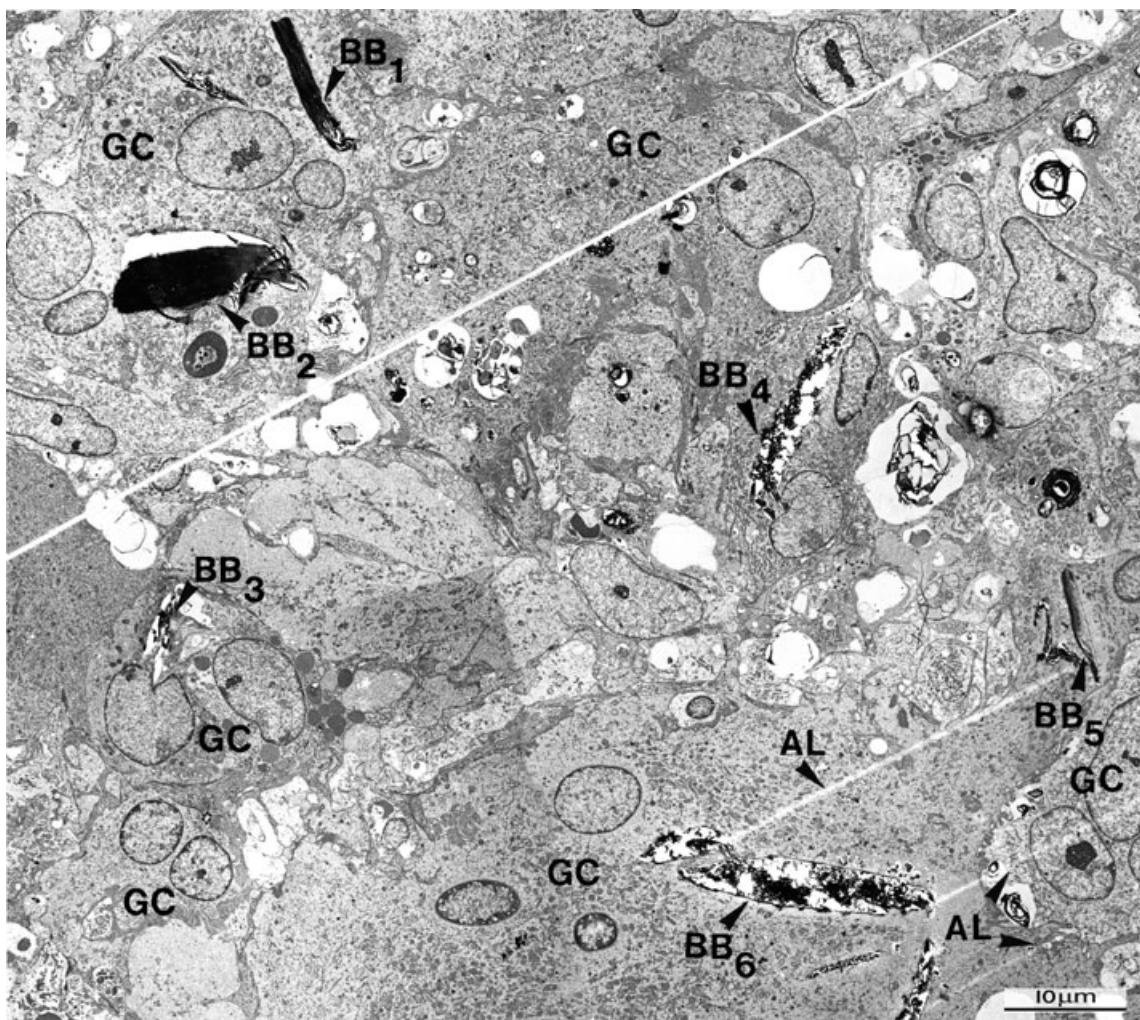

Figure 16 Low magnification transmission electron micrograph showing the profiles of several giant cells within the apical periodontitis shown in Figs. 14 & 15. Note the presence of many slit-like inclusion bodies (BB₁ to BB₆), which contain a highly electron-dense material. This material may remain intact within the inclusion body, may be pushed away from its original site (BB₂) or may appear disintegrated (BB₃ and BB₄) by the tissue processing. Note the lines of artefacts AL, which are created by portions of the electron dense material having been carried away by the knife-edge, leaving tracts behind. Original magnification $\times 1880$. From Nair *et al.* (1990b). Printed with permission from Lippincott Williams & Wilkins[®].

the lesion by scar tissue (Fig. 19) that may be misdiagnosed as a radiographic sign of failed endodontic treatment. Little is known about the tissue dynamics of periapical healing after non-surgical root canal treatment and periapical surgery. However, certain deductions can be made from the data available on normal healing and guided regeneration of the marginal periodontium. Various tissue cells participate in the healing process. The pattern of healing depends on several factors, two of which are decisive. They are the regeneration potential and the speed with which the tissue cells bordering the defect react (Karring *et al.*

1980, 1993, Nyman *et al.* 1982, Schroeder 1986). A periapical scar probably develops because precursors of soft connective tissue colonize both the root tip and periapical tissue; this may occur before the appropriate cells, which have the potential to restore various structural components of the apical periodontium are able to do so (Nair *et al.* 1999).

Conclusions

This review of the literature leads to the conclusion that there are six biological factors that contribute to the

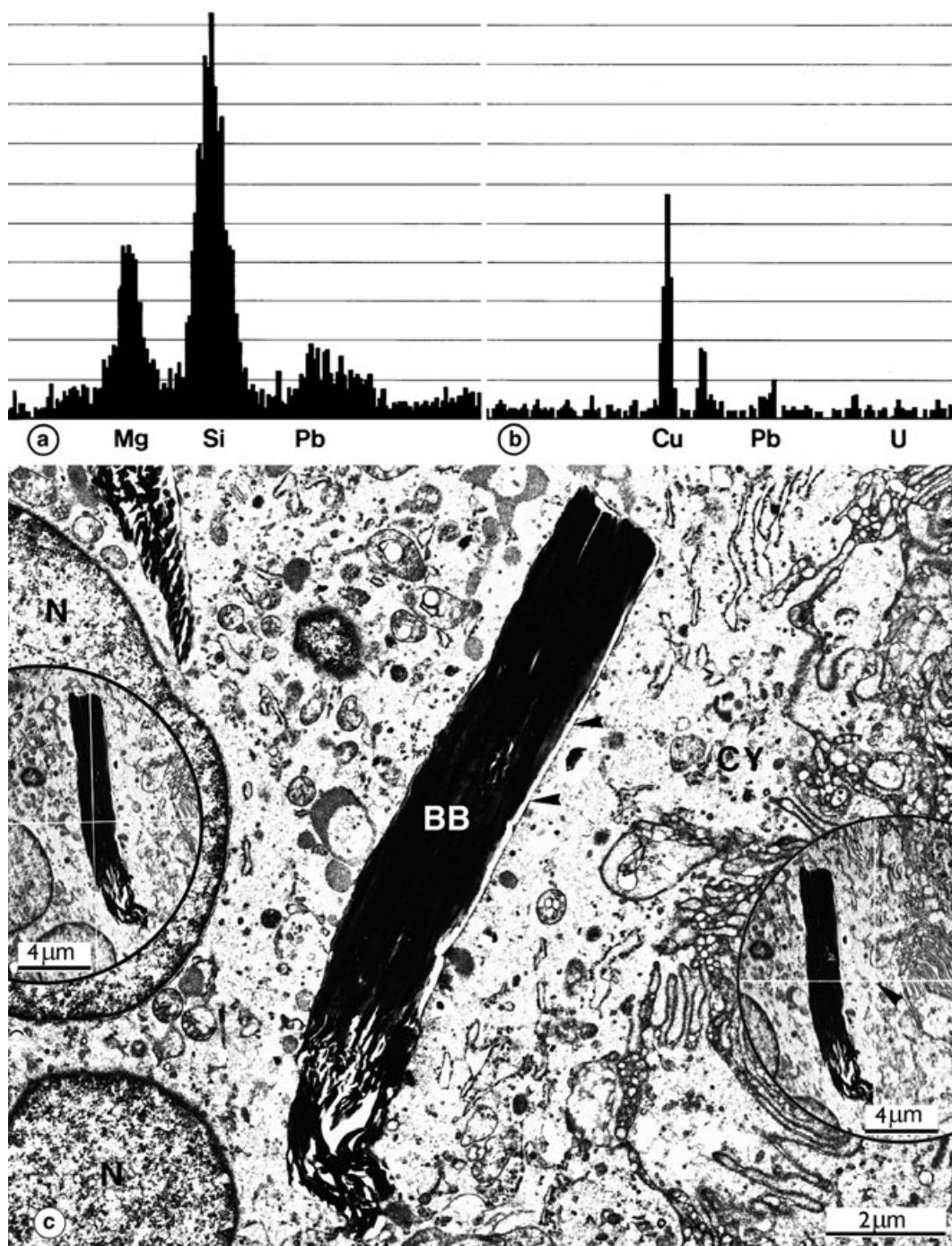

Figure 17 High magnification transmission electron micrograph (c) of the intact birefringent body labelled BB1 in Fig. 3. Note the distinct delimiting membrane around the birefringent body (BB). Energy-dispersive X-ray microanalysis of the electron dense material done in scanning-transmission electron microscope (STEM: done at the point where the two hairlines perpendicular to each other cross in the left inset) revealed the presence of silicon (Si), magnesium (Mg) and lead (Pb) in (a) whereas another site in the neighbouring cytoplasm of the same giant cell (right inset) does not show the presence of Si and Mg (b). Lead and uranium (U) are used for section contrasting and emission in copper (Cu) is from the section-supporting grid made of copper. Original magnification $\times 11\,000$; insets $\times 3300$. From Nair *et al.* (1990b). Printed with permission from Lippincott Williams & Wilkins[®].

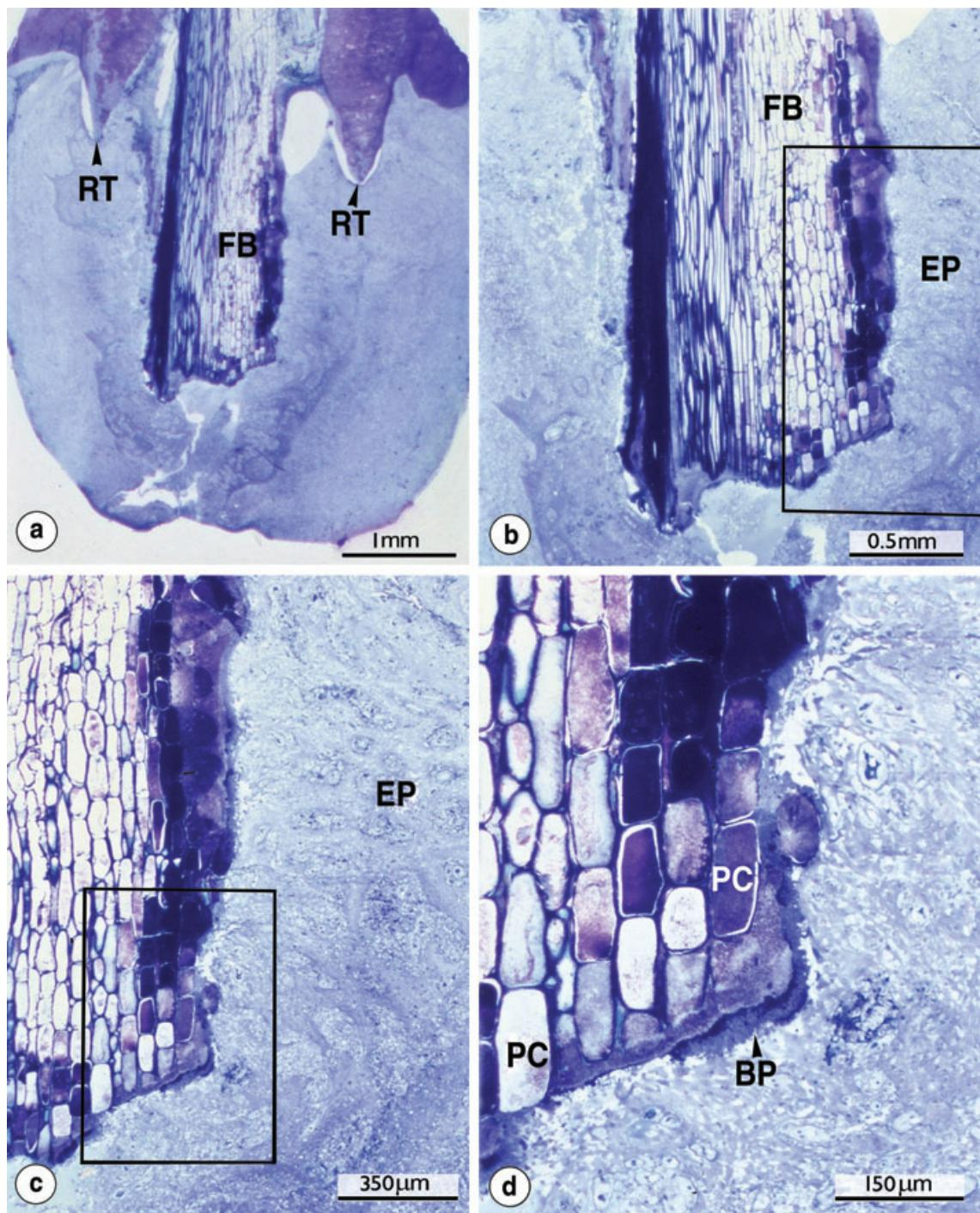

Figure 18 A massive paper-point granuloma affecting a root-canal-treated human tooth (a). The demarcated area in (b) is magnified in (c) and that in the same is further magnified in (d). Note the tip of the paper point (FB) projecting into the apical periodontitis lesion and the bacterial plaque (BP) adhering to the surface of the paper point. RT, root tip; EP, epithelium; PC, plant cell. Original magnifications: (a) $\times 20$, (b) $\times 40$, (c) $\times 60$, (d) $\times 150$. From P.N.R. Nair, Pathology of apical periodontitis. In: Ørstavik D, Pitt Ford TR, eds: Essential Endodontontology. Oxford, 1998.

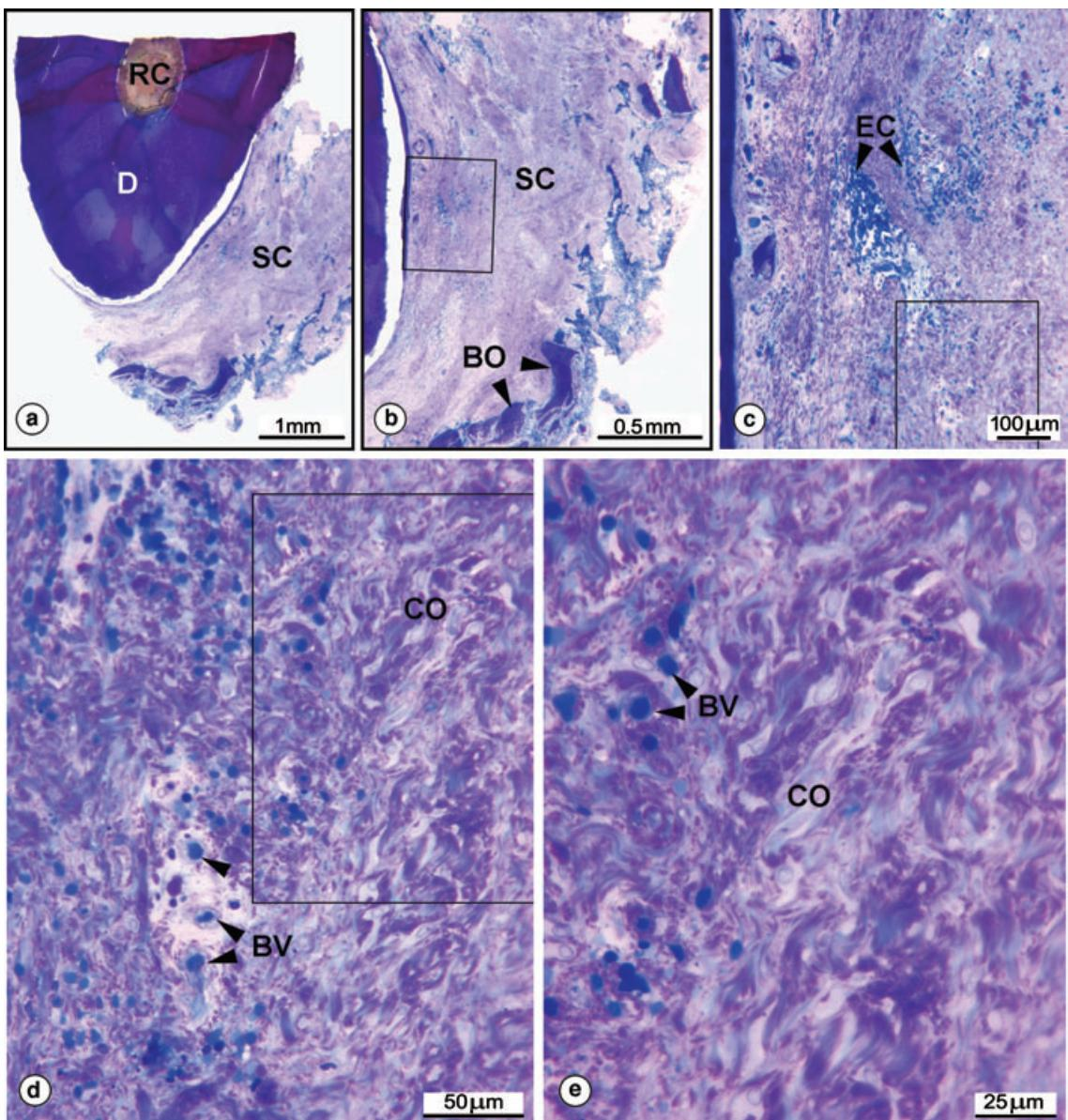

Figure 19 Periapical scar (SC) of a root canal (RC)-treated tooth after 5-year follow-up and surgery. The rectangular demarcated areas in (b-d) are magnified in (c-e), respectively. The scar tissue reveals bundles of collagen fibres (CO), blood vessels (BV) and erythrocytes due to haemorrhage. Infiltrating inflammatory cells are notably absent. Original magnifications: (a) $\times 14$, (b) $\times 35$, (c) $\times 90$, (d) $\times 340$, (e) $\times 560$. Adapted from Nair *et al.* (1999). Reprinted with permission from Elsevier[®].

persistence of periapical radiolucency after root canal treatment. These are: (i) intraradicular infection persisting in the complex apical root canal system; (ii) extraradicular infection, generally in the form of periapical actinomycosis; (iii) extruded root canal filling or other exogenous materials that cause a foreign body reaction; (iv) accumulation of endogenous cholesterol crystals that irritate periapical tissues; (v) true cystic

lesions, and (vi) scar tissue healing of the periapex. It must be emphasized that of all these factors, residual microbes in the apical portion of the root canal system is the major cause of apical periodontitis persisting post-treatment in both poorly and properly treated cases. Extraradicular actinomycosis, true cysts, foreign-body reaction and scar tissue healing are of rare occurrence. However, the presence of a suspected causative agent

does not imply an aetiological relationship of the agent to the development and/or maintenance of the disease. It is also necessary to differentiate between a mere presence and the ability of the agent to induce the disease or similar pathological changes in susceptible experimental animals. This is particularly important in infectious diseases in which the microbes have to be present within the body milieu. In apical periodontitis and periodontal diseases, the microbes are stationed in the necrotic pulp or periodontal pocket, which are outside the body milieu. Viable and metabolically active microbes present at those locations would release antigenic molecules that irritate periodontal tissues both at the apical and marginal sites to cause inflammation, irrespective of them living there with or without virulence and tissue invasiveness. Nevertheless, among the viruses (Sabeti *et al.* 2003a,b,c, Sabeti & Slots 2004) and various species of other microorganisms that have been reported to be associated with persistent apical periodontitis (Molander *et al.* 1998, Sundqvist *et al.* 1998, Peciuliene *et al.* 2000, Hancock *et al.* 2001, Pinheiro *et al.* 2003, Siqueira & Rôcas 2004, Fouad *et al.* 2005) a positive experimental follow-up has been completed only with *Actinomyces israelii* (Figdor *et al.* 1992). The periapical disease-producing ability of other reported infectious agents, either singly or in combination, has yet to be demonstrated. Among the probable non-microbial agents that have been identified in association with persisting apical periodontitis, a positive tissue irritating ability has been experimentally demonstrated for fine particulate gutta-percha (Sjögren *et al.* 1995) and cholesterol crystals (Nair *et al.* 1998).

While intraradicular infection is the *essential cause* of apical periodontitis affecting teeth that have not undergone root canal treatment and probably the *major cause* of persistent apical periodontitis, the cherished goal of endodontic treatment has been to eliminate infectious agents or to substantially reduce the microbial load from the root canal and to prevent re-infection by root filling (Nair 2004, Nair *et al.* 2005). Periapical healing of some teeth occurs even when microbes are present in the canals at the time of filling (Sjögren *et al.* 1997). Microbes may be present in quantities and virulence that may be sub-critical to sustain the inflammation of the periapex, or that they remain in a location where they cannot communicate with the periapical tissues (Nair *et al.* 2005). The great anatomical complexity of the root canal system (Hess 1921, Perrini & Castagnola 1998) and the organization of the microbes into protected adhesive biofilms

(Costerton & Stewart 2000, Costerton *et al.* 2003) composed of microbial cells embedded in a hydrated exopolysaccharide-complex in micro-colonies (Nair 1987, Nair *et al.* 2005) make it unlikely that a sterile canal-system can be achieved by contemporary technology in endodontics (Nair *et al.* 2005). As the primacy of residual intracanal infection in persistent apical periodontitis has been recognized (Nair *et al.* 1990a), the main target of treatment should be the microorganisms residing within the complex root canal system.

However, the tissue dynamics of apical periodontitis persisting from foreign body reaction and cystic condition are not dependent on the presence or absence of infectious agents/irritants in the root canal. The host defence cells that accumulate in sites of foreign body reaction and reside in cystic lesions are not only unable to resolve the pathology, but are also major sources of inflammatory and bone resorptive cytokines and other mediators. There is clinical and histological evidence that the presence of tissue-irritating foreign materials at the periapex, such as extruded root-filling materials, endodontic paper-points, particles of foods and accumulation of endogenous cholesterol crystals, adversely affect post-treatment healing of the periapical tissues. The overall prevalence of foreign body reaction at the periapex and cystic lesions among persistent apical periodontitis is currently unknown, but the occurrence of such cases may be very rare. Nevertheless, initiation of a foreign body reaction in periapical tissues by exogenous materials, endogenous cholesterol and cystic transformation of the lesion delay or prevent post-treatment healing. In well-treated teeth with adequate root fillings, a non-surgical retreatment is unlikely to resolve the problem, as it does not remove the offending objects, substances and pathology that exist beyond the root canal (Koppang *et al.* 1989, 1992, Nair *et al.* 1990a,b, 1993, 1999). Currently, a clinical differential diagnosis for the existence of these extraradicular causative agents of persistent apical periodontitis is not possible. Further, the great majority of persistent apical periodontitis are caused by residual infection in the complex apical root canal system (Hess 1921, Perrini & Castagnola 1998). It is not guaranteed that an orthograde root canal retreatment of an otherwise well-treated tooth can eradicate the residual intraradicular infection. Therefore, with cases of asymptomatic, persistent, periapical radiolucencies, clinicians should consider the necessity of removing the extraradicular factors through apical surgery (Kim 2002), in order to improve the long-term outcome of treatment. Apical

surgery provides an opportunity to remove the extra-radicular agents that sustain the apical radiolucency post-treatment and simultaneously allows a retrograde access to any potential infection in the apical portion of the root canal system that can also be removed or sealed within the canal by a retrograde filling of the apical root canal system (Nair 2003a).

Acknowledgements

The author is indebted to Mrs Margrit Amstad-Jossi for skilful technical assistance. Some parts of this article are heavily adapted from a previous publication by the author, *Critical Reviews in Oral Biology and Medicine*, 15:348–81, 2005.

References

- Abdulla YH, Adams CWM, Morgan RS (1967) Connective tissue reactions to implantation of purified sterol, sterol esters, phosphoglycerides, glycerides and free fatty acids. *Journal of Pathology and Bacteriology* **94**, 63–71.
- Abou-Rass M, Bogen G (1997) Microorganisms in closed periapical lesions. *International Endodontic Journal* **31**, 39–47.
- Adams CWM, Morgan RS (1967) The effect of saturated and polyunsaturated lecithins on the resorption of 4–14C-cholesterol from subcutaneous implants. *Journal of Pathology and Bacteriology* **94**, 73–6.
- Adams CWM, Bayliss OB, Ibrahim MZM, Webster MW Jr (1963) Phospholipids in atherosclerosis: the modification of the cholesterol granuloma by phospholipid. *Journal of Pathology and Bacteriology* **86**, 431–6.
- Anderson WAD (1996) *Pathology*, 5th edn. St Louis, MO: CV Mosby.
- Andreasen JO, Rud J (1972) A histobacteriologic study of dental and periapical structures after endodontic surgery. *International Journal of Oral Surgery* **1**, 272–81.
- Batty I (1958) *Actinomyces odontolyticus*, a new species of actinomycete regularly isolated from deep carious dentine. *Journal of Pathology and Bacteriology* **75**, 455–9.
- Baumann L, Rossman SR (1956) Clinical, roentgenologic and histologic findings in teeth with apical radiolucent areas. *Oral Surgery, Oral Medicine and Oral Pathology* **9**, 1330–6.
- Bayliss OB (1976) The giant cell in cholesterol resorption. *British Journal of Experimental Pathology* **57**, 610–8.
- Bergenholtz G, Spångberg L (2004) Controversies in endodontics. *Critical Reviews in Oral Biology and Medicine* **15**, 99–114.
- Bhaskar SN (1966) Periapical lesion – types, incidence and clinical features. *Oral Surgery, Oral Medicine and Oral Pathology* **21**, 657–71.
- Block RM, Bushell A, Rodrigues H, Langeland K (1976) A histopathologic, histobacteriologic, and radiographic study of periapical endodontic surgical specimens. *Oral Surgery, Oral Medicine and Oral Pathology* **42**, 656–78.
- Brown AMS, Theaker JM (1987) Food induced granuloma – an unusual cause of a submandibular mass with observations on the pathogenesis of hyalin bodies. *British Journal of Maxillofacial Surgery* **25**, 433–6.
- Browne RM (1971) The origin of cholesterol in odontogenic cysts in man. *Archives of Oral Biology* **16**, 107–13.
- Browne RM, O'Riordan BC (1966) Colony of *Actinomyces*-like organism in a periapical granuloma. *British Dental Journal* **120**, 603–6.
- Buchanan BB, Pine L (1962) Characterization of a propionic acid producing actinomycete, *Actinomyces propionicus*, sp nov. *Journal of General Microbiology* **28**, 305–23.
- Byström A, Claeson R, Sundqvist G (1985) The antibacterial effect of camphorated paramonochlorophenol, camphorated phenol and calcium hydroxide in the treatment of infected root canals phenol. *Endodontics and Dental Traumatology* **1**, 170–5.
- Byström A, Happonen RP, Sjögren U, Sundqvist G (1987) Healing of periapical lesions of pulpless teeth after endodontic treatment with controlled asepsis. *Endodontics and Dental Traumatology* **3**, 58–63.
- Cheung GS, Ho MW (2001) Microbial flora of root canal-treated teeth associated with asymptomatic periapical radiolucent lesions. *Oral Microbiology and Immunology* **16**, 332–7.
- Christianson OO (1939) Observations on lesions produced in arteries of dogs by injection of lipids. *Archives of Pathology* **27**, 1011–20.
- Coleman DL, King RN, Andrade JD (1974) The foreign body reaction: a chronic inflammatory response. *Journal of Biomedical Materials Research* **8**, 199–211.
- Costerton JW, Stewart PS (2000) Biofilms and device-related infections. In: Nataro PJ, Balser MJ, Cunningham-Rundels S, eds. *Persistent Bacterial Infections*. Washington, DC: ASM Press, pp. 423–39.
- Costerton W, Veech R, Shirtliff M, Pasmore M, Post C (2003) The application of biofilm science to the study and control of chronic bacterial infections. *Journal of Clinical Investigations* **112**, 1466–77.
- Dunlap CL, Barker BF (1977) Giant cell hyalin angiopathy. *Oral Surgery, Oral Medicine and Oral Pathology* **44**, 587–91.
- Engström B (1964) The significance of enterococci in root canal treatment. *Odontological Review* **15**, 87–106.
- Evans M, Davies JK, Sundqvist G, Figdor D (2002) Mechanisms involved in the resistance of *Enterococcus faecalis* to calcium hydroxide. *International Endodontic Journal* **35**, 221–8.
- Fabricius L, Dahlén G, Holm SC, Möller Å Jr (1982a) Influence of combinations of oral bacteria on periapical tissues of monkeys. *Scandinavian Journal of Dental Research* **90**, 200–6.
- Fabricius L, Dahlén G, Öhman AE, Möller Å Jr (1982b) Predominant indigenous oral bacteria isolated from infected

- root canal after varied times of closure. *Scandinavian Journal of Dental Research* **90**, 134–44.
- Figdor D, Davies J (1997) Cell surface structures of *Actinomyces israelii*. *Australian Dental Journal* **42**, 125–8.
- Figdor D, Sjögren U, Sorlin S, Sundqvist G, Nair PNR (1992) Pathogenicity of *Actinomyces israelii* and *Arachnia propionica*: experimental infection in guinea pigs and phagocytosis and intracellular killing by human polymorphonuclear leukocytes in vitro. *Oral Microbiology and Immunology* **7**, 129–36.
- Figdor D, Davies JK, Sundqvist G (2003) Starvation survival, growth and recovery of *Enterococcus faecalis* in human serum. *Oral Microbiology and Immunology* **18**, 234–9.
- Fouad AF, Zerella J, Barry J, Sapangberg LS (2005) Molecular detection of *Enterococcus* species in root canals of therapy-resistant endodontic infections. *Oral Surgery, Oral Medicine, Oral Pathology, Oral Radiology and Endodontics* **99**, 112–8.
- Friedman S (2003) Editorial. Etiological factors in endodontic post-treatment disease: apical periodontitis associated with root filled teeth. *Endodontic Topics* **6**, 1–2.
- Fukushima H, Yamamoto K, Hirohata K, Sagawa H, Leung KP, Walker CB (1990) Localization and identification of root canal bacteria in clinically asymptomatic periapical pathosis. *Journal of Endodontics* **16**, 534–8.
- Gatti JJ, Dobeck JM, Smith C, Socransky SS, Skobe Z (2000) Bacteria of asymptomatic periradicular endodontic lesions identified by DNA-DNA hybridization. *Endodontics and Dental Traumatology* **16**, 197–204.
- Grahmén H, Hansson L (1961) The prognosis of pulp and root canal therapy: a clinical and radiographic follow-up examination. *Odontologisk Revy* **12**, 146–65.
- Hancock H, Sigurdsson A, Trope M, Moiseiwitsch J (2001) Bacteria isolated after unsuccessful endodontic treatment in a North American population. *Oral Surgery, Oral Medicine and Oral Pathology* **91**, 579–86.
- Happonen RP (1986) Periapical actinomycosis: a follow-up study of 16 surgically treated cases. *Endodontics and Dental Traumatology* **2**, 205–9.
- Happonen RP, Söderling E, Viander M, Linko-Kettunen L, Pelliniemi LJ (1985) Immunocytochemical demonstration of *Actinomyces* species and *Arachnia propionica* in periapical infections. *Journal of Oral Pathology* **14**, 405–13.
- Harndt E (1926) Histo-bakteriologische Studie bei Parodontitis chronika granulomatosa. *Korrespondent-Blatt für Zahnärzte* **50**, 330–5, 65–70, 99–404, 26–33.
- Harrison JD, Martin IC (1986) Oral vegetable granuloma: ultrastructural and histological study. *Journal of Oral Pathology* **23**, 346–50.
- Harz CO (1879) *Actinomyces bovis*, ein neuer Schimmel in den Geweben des Rindes. *Deutsche Zeitschrift für Thiermedizin. Leipzig* **5**(2 Suppl.), 125–40.
- Head MA (1956) Foreign body reaction to inhalation of lentil soup: giant cell pneumonia. *Journal of Clinical Pathology* **9**, 295–9.
- Hess W (1921) Formation of root canal in human teeth. *The Journal of the National Dental Association* **3**, 704–34.
- Hirsch EF (1938) Experimental tissue lesions with mixtures of human fat, soaps and cholesterol. *Archives of Pathology* **25**, 35–9.
- Holland R, De Souza V, Nery MJ, de Mello W, Bernabé PFE, Filho JAO (1980) Tissue reactions following apical plugging of the root canal with infected dentin chips. *Oral Surgery, Oral Medicine and Oral Pathology* **49**, 366–9.
- Howell A, Jordan HV, Georg LK, Pine L (1965) *Odontomyces viscosus* gen nov spec nov. A filamentous microorganism isolated from periodontal plaque in hamsters. *Sabouraudia* **4**, 65–7.
- Hylton RP, Samules HS, Oatis GW (1970) Actinomycosis: is it really rare? *Oral Surgery, Oral Medicine and Oral Pathology* **29**, 138–47.
- Iwu C, MacFarlane TW, MacKenzie D, Stenhouse D (1990) The microbiology of periapical granulomas. *Oral Surgery, Oral Medicine and Oral Pathology* **69**, 502–5.
- Kakehashi S, Stanley HR, Fitzgerald RJ (1965) The effects of surgical exposures of dental pulps in germ-free and conventional laboratory rats. *Oral Surgery, Oral Medicine and Oral Pathology* **20**, 340–9.
- Kapsimalis P, Garrington GE (1968) Actinomycosis of the periapical tissues. *Oral Surgery, Oral Medicine and Oral Pathology* **26**, 374–80.
- Karring T, Nyman S, Lindhe J (1980) Healing following implantation of periodontitis affected roots into bone tissue. *Journal of Clinical Periodontology* **7**, 96–105.
- Karring T, Nyman S, Gottlow J, Laurell L (1993) Development of the biological concept of guided tissue regeneration – animal and human studies. *Periodontology 2000* **1**, 26–35.
- Kerekes K, Tronstad L (1979) Long-term results of endodontic treatment performed with standardized technique. *Journal of Endodontics* **5**, 83–90.
- Kim S (2002) Endodontic microsurgery. In: Cohen S, Burns RC, eds. *Pathways of the Pulp*, 8th edn. Philadelphia: Mosby, pp. 683–725.
- King OH (1978) 'Giant cell hyaline angiopathy': pulse granuloma by another name? *Presented at the 32nd Annual Meeting of the American Academy of Oral Pathologists*, Fort Lauderdale.
- Knoblich R (1969) Pulmonary granulomatosis caused by vegetable particles. So-called lentil pulse granuloma. *American Review of Respiratory Diseases* **99**, 380–9.
- Koppang HS, Koppang R, Solheim T, Aarnes H, Stølen SØ (1987) Identification of cellulose fibers in oral biopsies. *Scandinavian Journal of Dental Research* **95**, 165–73.
- Koppang HS, Koppang R, Solheim T, Aarnes H, Stølen SØ (1989) Cellulose fibers from endodontic paper points as an etiologic factor in postendodontic periapical granulomas and cysts. *Journal of Endodontics* **15**, 369–72.
- Koppang HS, Koppang R, Stølen SØ (1992) Identification of common foreign material in postendodontic granulomas and cysts. *Journal of the Dental Association of South Africa* **47**, 210–6.

- Kronfeld R (1939) *Histopathology of the Teeth and Their Surrounding Structures*. Philadelphia: Lea & Febiger.
- Lalonde ER (1970) A new rationale for the management of periapical granulomas and cysts. An evaluation of histopathological and radiographic findings. *Journal of the American Dental Association* **80**, 1056–9.
- Lalonde ER, Luebke RG (1968) The frequency and distribution of periapical cysts and granulomas. *Oral Surgery, Oral Medicine and Oral Pathology* **25**, 861–8.
- Langeland MA, Block RM, Grossman LI (1977) A histopathologic and histobacteriologic study of 35 periapical endodontic surgical specimens. *Journal of Endodontics* **3**, 8–23.
- Laux M, Abbott P, Pajarola G, Nair PNR (2000) Apical inflammatory root resorption: a correlative radiographic and histological assessment. *International Endodontic Journal* **33**, 483–93.
- Lin LM, Pascon EA, Skribner J, Gängler P, Langeland K (1991) Clinical, radiographic, and histologic study of endodontic treatment failures. *Oral Surgery, Oral Medicine and Oral Pathology* **71**, 603–11.
- Linenberg WB, Waldron CA, DeLaune GF (1964) A clinical roentgenographic and histopathologic evaluation of periapical lesions. *Oral Surgery, Oral Medicine and Oral Pathology* **17**, 467–72.
- Love RM, Jenkinson HF (2002) Invasion of dentinal tubules by oral bacteria. *Critical Reviews in Oral Biology and Medicine* **13**, 171–83.
- Love RM, McMillan MD, Jenkinson HF (1997) Invasion of dentinal tubules by oral Streptococci is associated with collagen regeneration mediated by the antigen I/II family of polypeptides. *Infection and Immunity* **65**, 5157–64.
- Martin IC, Harrison JD (1984) Periapical actinomycosis. *British Dental Journal* **156**, 169–70.
- McGhee JR, Michalek SM, Cassel GH (1982) *Dental Microbiology*. Philadelphia: Harper & Row.
- Mincer HH, McCoy JM, Turner JE (1979) Pulse granuloma of the alveolar ridge. *Oral Surgery, Oral Medicine and Oral Pathology* **48**, 126–30.
- Molander A, Reit C, Dahlén G, Kvist T (1998) Microbiological status of root filled teeth with apical periodontitis. *International Endodontic Journal* **31**, 1–7.
- Möller Å Jr (1966) *Microbiological Examination of Root Canals and Periapical Tissues of Human Teeth (Thesis)*. Akademiförlaget. Göteborg, Sweden: University of Göteborg.
- Molven O (1976) The frequency, technical standard and results of endodontic therapy. *Norske Tannlaegeforenings Tidende* **86**, 142–7.
- Molven O, Halse A (1988) Success rates for gutta-percha and Klorperka N-Ø root fillings made by undergraduate students: radiographic findings after 10–17 years. *International Endodontic Journal* **21**, 243–50.
- Monteleone L (1963) Actinomycosis. *Journal of Oral Surgery, Anesthesia and Hospital Dental Service* **21**, 313–8.
- Mortensen H, Winther JE, Birn H (1970) Periapical granulomas and cysts. *Scandinavian Journal of Dental Research* **78**, 241–50.
- Nagaoka S, Miyazaki Y, Liu HJ, Iwamoto Y, Kitano M, Kawagoe M (1995) Bacterial invasion into dentinal tubules in human vital and nonvital teeth. *Journal of Endodontics* **21**, 70–3.
- Nair PNR (1987) Light and electron microscopic studies of root canal flora and periapical lesions. *Journal of Endodontics* **13**, 29–39.
- Nair PNR (1997) Apical periodontitis: a dynamic encounter between root canal infection and host response. *Periodontology 2000* **13**, 121–48.
- Nair PNR (1998) New perspectives on radicular cysts: do they heal? *International Endodontic Journal* **31**, 155–60.
- Nair PNR (1999) Cholesterol as an aetiological agent in endodontic failures – a review. *Australian Endodontic Journal* **25**, 19–26.
- Nair PNR (2003a) Non-microbial etiology: foreign body reaction maintaining post-treatment apical periodontitis. *Endodontic Topics* **6**, 96–113.
- Nair PNR (2003b) Non-microbial etiology: periapical cysts sustain post-treatment apical periodontitis. *Endodontic Topics* **6**, 114–34.
- Nair PNR (2004) Pathogenesis of apical periodontitis and the causes of endodontic failures. *Critical Reviews in Oral Biology and Medicine* **15**, 348–81.
- Nair PNR, Schroeder HE (1984) Periapical actinomycosis. *Journal of Endodontics* **10**, 567–70.
- Nair PNR, Sjögren U, Kahnberg KE, Krey G, Sundqvist G (1990a) Intraradicular bacteria and fungi in root-filled, asymptomatic human teeth with therapy-resistant periapical lesions: a long-term light and electron microscopic follow-up study. *Journal of Endodontics* **16**, 580–8.
- Nair PNR, Sjögren U, Krey G, Sundqvist G (1990b) Therapy-resistant foreign-body giant cell granuloma at the periphery of a root-filled human tooth. *Journal of Endodontics* **16**, 589–95.
- Nair PNR, Sjögren U, Schumacher E, Sundqvist G (1993) Radicular cyst affecting a root-filled human tooth: a long-term post-treatment follow-up. *International Endodontic Journal* **26**, 225–33.
- Nair PNR, Pajarola G, Schroeder HE (1996) Types and incidence of human periapical lesions obtained with extracted teeth. *Oral Surgery, Oral Medicine and Oral Pathology* **81**, 93–102.
- Nair PNR, Sjögren U, Sundqvist G (1998) Cholesterol crystals as an etiological factor in non-resolving chronic inflammation: an experimental study in guinea pigs. *European Journal of Oral Sciences* **106**, 644–50.
- Nair PNR, Sjögren U, Figdor D, Sundqvist G (1999) Persistent periapical radiolucencies of root filled human teeth, failed endodontic treatments and periapical scars. *Oral Surgery, Oral Medicine and Oral Pathology* **87**, 617–27.
- Nair PNR, Henry S, Cano V, Vera J (2005) Microbial status of apical root canal system of human mandibular first molars

- with primary apical periodontitis after 'one-visit' endodontic treatment. *Oral Surgery, Oral Medicine, Oral Pathology, Oral Radiology and Endodontontology* **99**, 231–52.
- Nobuhara WK, Del Rio CE (1993) Incidence of periradicular pathoses in endodontic treatment failures. *Journal of endodontics* **19**, 315–8.
- Nyman S, Lindhe J, Karring T, Rylander H (1982) New attachment following surgical treatment of human periodontal disease. *Journal of Clinical Periodontology* **9**, 290–6.
- Oppenheimer S, Miller GS, Knopf K, Blechman H (1978) Periapical actinomycosis. *Oral Surgery, Oral Medicine and Oral Pathology* **46**, 101–6.
- Patterson SS, Shafer WG, Healey HJ (1964) Periapical lesions associated with endodontically treated teeth. *Journal of the American Dental Association* **68**, 191–4.
- Peciuliene V, Balciuniene I, Eriksen H, Haapasalo M (2000) Isolation of Enterococcus faecalis in previously root filled canals in a Lithuanian population. *Journal of Endodontics* **26**, 593–5.
- Peciuliene V, Reynaud A, Balciuniene I, Haapasalo M (2001) Isolation of yeasts and enteric bacteria in root-filled teeth with chronic apical periodontitis. *International Endodontic Journal* **34**, 429–34.
- Penick EC (1961) Periapical repair by dense fibrous connective tissue following conservative endodontic therapy. *Oral Surgery, Oral Medicine and Oral Pathology* **14**, 239–42.
- Perrini N, Castagnola L (1998) W. Hess & O. Keller's Anatomical Plates: Studies on the Anatomical Structure of Root Canals in Human Dentition by a Method of Making the Tooth Substance Transparent (1928). Lainate (MI), Italy: Altini Comunicazioni Grafiche.
- Peters LB, Wesselink PR, Moorer WR (1995) The fate and the role of bacteria left in root dentinal tubules. *International Endodontic Journal* **28**, 95–9.
- Pinheiro ET, Gomes BPFA, Ferraz CCR, Sousa ELR, Teixeira FB, Souza-Filho FJ (2003) Microorganisms from canals of root filled teeth with periapical lesions. *International Endodontic Journal* **36**, 1–11.
- Priebe WA, Lazansky JP, Wuehrmann AH (1954) The value of the roentgenographic film in the differential diagnosis of periapical lesions. *Oral Surgery, Oral Medicine and Oral Pathology* **7**, 979–83.
- Rolph HJ, Lennon A, Riggio MP et al (2001) Molecular identification of microorganisms from endodontic infections. *Journal of Clinical Microbiology* **39**, 3282–9.
- Sabeti M, Slots J (2004) Herpesviral-bacterial coinfection in periapical pathosis. *Journal of Endodontics* **30**, 69–72.
- Sabeti M, Simon JH, Nowzari H, Slots J (2003a) Cytomegalovirus and Epstein-Barr virus active infection in periapical lesions of teeth with intact crowns. *Journal of Endodontics* **29**, 321–3.
- Sabeti M, Simon JH, Slots J (2003b) Cytomegalovirus and Epstein-Barr virus are associated with symptomatic periapical pathosis. *Oral Microbiology and Immunology* **18**, 327–8.
- Sabeti M, Valles Y, Nowzari H, Simon JH, Kermani-Arab V, Slots J (2003c) Cytomegalovirus and Epstein-Barr virus DNA transcription in endodontic symptomatic lesions. *Oral Microbiology and Immunology* **18**, 104–8.
- Sakellariou PL (1996) Periapical actinomycosis: report of a case and review of the literature. *Endodontics and Dental Traumatology* **12**, 151–4.
- Samanta A, Malik CP, Aikat BW (1975) Periapical actinomycosis. *Oral Surgery, Oral Medicine and Oral Pathology* **39**, 458–62.
- Schroeder HE (1986) *The Periodontium, Vol. V/5, Handbook of Microscopic Anatomy*. Berlin: Springer-Verlag.
- Sedgley CM, Messer H (1993) Long-term retention of a paper-point in the periapical tissues: a case report. *Endodontics and Dental Traumatology* **9**, 120–3.
- Seltzer S (1988) *Endodontontology*, 2nd edn. Philadelphia: Lea & Febiger.
- Seltzer S, Bender IB, Turkenkopf S (1963) Factors affecting successful repair after root canal treatment. *Journal of the American Dental Association* **67**, 651–62.
- Seltzer S, Bender IB, Smith J, Freedman I, Nazimov H (1967) Endodontic failures – an analysis based on clinical, roentgenographic, and histologic findings. Parts I and II. *Oral Surgery, Oral Medicine and Oral Pathology* **23**, 500–30.
- Shear M (1963) The histogenesis of dental cysts. *Dental Practitioner* **13**, 238–43.
- Sherman FE, Moran TJ (1954) Granulomas of stomach. Response to injury of muscle and fibrous tissue of wall of human stomach. *American Journal of Clinical Pathology* **24**, 415–21.
- Shovelton DS (1964) The presence and distribution of micro-organisms within non-vital teeth. *British Dental Journal* **117**, 101–7.
- Simon JHS (1980) Incidence of periapical cysts in relation to the root canal. *Journal of Endodontics* **6**, 845–8.
- Simon JHS, Chimenti Z, Mintz G (1982) Clinical significance of the pulse granuloma. *Journal of Endodontics* **8**, 116–9.
- Siqueira JF Jr, Rôcas IN (2004) Polymerase chain reaction-based analysis of microorganisms associated with failed endodontic treatment. *Oral Surgery, Oral Medicine, Oral Pathology, Oral Radiology and Endodontics* **97**, 85–94.
- Sjögren U, Happonen RP, Kahnberg KE, Sundqvist G (1988) Survival of *Arachnia propionica* in periapical tissue. *International Endodontic Journal* **21**, 277–82.
- Sjögren U, Hägglund B, Sundqvist G, Wing K (1990) Factors affecting the long-term results of endodontic treatment. *Journal of Endodontics* **16**, 498–504.
- Sjögren U, Sundqvist G, Nair PNR (1995) Tissue reaction to gutta-percha of various sizes when implanted subcutaneously in guinea pigs. *European Journal of Oral Sciences* **103**, 313–21.
- Sjögren U, Figdor D, Persson S, Sundqvist G (1997) Influence of infection at the time of root filling on the outcome of endodontic treatment of teeth with apical periodontitis

- (Published erratum appears in Int Endod J 1998, 31:148). *International Endodontic Journal* **30**, 297–306.
- Sjögren U, Mukohyama H, Roth C, Sundqvist G, Lerner UH (2002) Bone-resorbing activity from cholesterol-exposed macrophages due to enhanced expression of interleukin-1α. *Journal of Dental Research* **81**, 11–6.
- Slots J, Sabeti M, Simon JH (2003) Herpes virus in periapical pathosis: an etiopathologic relationship? *Oral Surgery, Oral Medicine, Oral Pathology, Oral Radiology and Endodontics* **96**, 327–31.
- Sommer RF, Ostrander F, Crowley M (1966) *Clinical Endodontics*, 3rd edn. Philadelphia: W.B. Saunders Co.
- Sonnabend E, Oh C-S (1966) Zur Frage des Epithels im apikalen Granulationsgewebe (Granulom) menschlicher Zähne. *Deutsche Zahnärztliche Zeitschrift* **21**, 627–43.
- Spain D, Aristizabal N (1962) Rabbit local tissue response to triglycerides, cholesterol and its ester. *Archives of Pathology* **73**, 94–7.
- Spain DM, Aristizabal N, Ores R (1959) Effect of estrogen on resolution of local cholesterol implants. *Archives of Pathology* **68**, 30–3.
- Spatafore CM, Griffin JA, Keyes GG, Wearden S, Skidmore AE (1990) Periapical biopsy report: an analysis over a 10-year period. *Journal of Endodontics* **16**, 239–41.
- Staub HP (1963) Röntgenologische Erfolgstatistik von Wurzelbehandlungen. Dr. med. dent. Thesis, University of Zurich, Switzerland.
- Stockdale CR, Chandler NP (1988) The nature of the periapical lesion – a review of 1108 cases. *Journal of Dentistry* **16**, 123–9.
- Storms JL (1969) Factors that influence the success of endodontic treatment. *Journal of Canadian Dental Association* **35**, 83–97.
- Strindberg LZ (1956) The dependence of the results of pulp therapy on certain factors. An analytic study based on radiographic and clinical follow-up examinations. *Acta Odontologica Scandinavica* **14**, 1–175.
- Sunde PT, Tronstad L, Eribe ER, Lind PO, Olsen I (2000) Assessment of periradicular microbiota by DNA-DNA hybridization. *Endodontics and Dental Traumatology* **16**, 191–6.
- Sunde PT, Olsen I, Debelian GJ, Tronstad L (2002) Microbiota of periapical lesions refractory to endodontic therapy. *Journal of Endodontics* **28**, 304–10.
- Sundqvist G (1976) Bacteriological studies of necrotic dental pulps. Dr. Odont. Thesis, University of Umeå, Umeå, Sweden.
- Sundqvist G, Figdor D (1998) Endodontic treatment of apical periodontitis. In: Orstavik D, Pitt Ford TR, eds. *Essential Endodontontology*. Oxford, UK: Blackwell, pp. 242–77.
- Sundqvist G, Reutervång CO (1980) Isolation of *Actinomyces israelii* from periapical lesion. *Journal of Endodontics* **6**, 602–6.
- Sundqvist G, Figdor D, Persson S, Sjögren U (1998) Microbiologic analysis of teeth with failed endodontic treatment and the outcome of conservative re-treatment. *Oral Surgery, Oral Medicine and Oral Pathology* **85**, 86–93.
- Talacko AA, Radden BG (1988a) Oral pulse granuloma: clinical and histopathological features. *International Journal of Oral and Maxillofacial Surgery* **17**, 343–6.
- Talacko AA, Radden BG (1988b) The pathogenesis of oral pulse granuloma: an animal model. *Journal of Oral Pathology* **17**, 99–105.
- Taylor E (1988) *Dorland's Illustrated Medical Dictionary*, 27th edn. Philadelphia: W.B. Saunders Co.
- Thompson L, Lovestedt SA (1951) An actinomyces-like organism obtained from the human mouth. *Proceedings of the Staff Meetings of Mayo Clinic* **26**, 169–75.
- Tronstad L, Barnett F, Riso K, Slots J (1987) Extraradicular endodontic infections. *Endodontics and Dental Traumatology* **3**, 86–90.
- Tronstad L, Barnett F, Cervone F (1990) Periapical bacterial plaque in teeth refractory to endodontic treatment. *Endodontics and Dental Traumatology* **6**, 73–7.
- Trott JR, Chebib F, Galindo Y (1973) Factors related to cholesterol formation in cysts and granulomas. *Journal of the Canadian Dental Association* **38**, 76–8.
- Valderhaug J (1974) A histologic study of experimentally induced periapical inflammation in primary teeth in monkeys. *International Journal of Oral Surgery* **3**, 111–23.
- Wais FT (1958) Significance of findings following biopsy and histologic study of 100 periapical lesions. *Oral Surgery, Oral Medicine and Oral Pathology* **11**, 650–3.
- Waltimo TMT, Siren EK, Torkko HLK, Olsen I, Haapasalo MPP (1997) Fungi in therapy-resistant apical periodontitis. *International Endodontic Journal* **30**, 96–101.
- Wayman BE, Murata M, Almeida RJ, Fowler CB (1992) A bacteriological and histological evaluation of 58 periapical lesions. *Journal of Endodontics* **18**, 152–5.
- Weir JC, Buck WH (1982) Periapical actinomycosis. *Oral Surgery, Oral Medicine and Oral Pathology* **54**, 336–40.
- White EW (1968) Paper point in mental foramen. *Oral Surgery, Oral Medicine and Oral Pathology* **25**, 630–2.
- Wilson M (1996) Susceptibility of oral bacterial biofilms to antimicrobial agents. *Journal of Medical Microbiology* **44**, 79–87.
- Winstock D (1980) Apical disease: an analysis of diagnosis and management with special reference to root lesion resection and pathology. *Annals of the Royal College of Surgeons of England* **62**, 171–9.
- Wolff M, Israel J (1891) Ueber Reinkultur des Actinomyces und seine Übertragbarkeit auf Thiere. *Archives der Pathologische Anatomie Physiologie und Klinische Medizin (Virchow)* **126**, 11–59.
- Yeagle PL (1988) *The Biology of Cholesterol*. Boca Raton, FL: CRC Press.
- Yeagle PL (1991) *Understanding Your Cholesterol*. San Diego, CA: Academic Press.
- Yusuf H (1982) The significance of the presence of foreign material periapically as a cause of failure of root treatment. *Oral Surgery, Oral Medicine and Oral Pathology* **54**, 566–74.